



Revista Brasileira de Parasitologia
Veterinária

ISSN: 0103-846X

zacariascbpv@fcav.unesp.br

Colégio Brasileiro de Parasitologia
Veterinária
Brasil

Pimentel de Souza, Clarissa; Gomes Verocai, Guilherme; Balbi, Margareth; Barbour
Scott, Fabio

Video otoscopy as a diagnostic tool for canine otoacariasis

Revista Brasileira de Parasitologia Veterinária, vol. 22, núm. 3, julio-septiembre, 2013, pp.
440-442

Colégio Brasileiro de Parasitologia Veterinária
Jaboticabal, Brasil

Available in: <http://www.redalyc.org/articulo.oa?id=397841489021>

- How to cite
- Complete issue
- More information about this article
- Journal's homepage in redalyc.org

redalyc.org

Scientific Information System

Network of Scientific Journals from Latin America, the Caribbean, Spain and Portugal

Non-profit academic project, developed under the open access initiative

Video otoscopy as a diagnostic tool for canine otoacariasis

Video otoscopia como técnica diagnóstica para otoacariase canina

Clarissa Pimentel de Souza^{1*}; Guilherme Gomes Verocai²; Margareth Balbi³; Fabio Barbour Scott¹

¹Laboratório de Quimioterapia Experimental em Parasitologia Veterinária, Departamento de Parasitologia Animal, Instituto de Veterinária, Universidade Federal Rural do Rio de Janeiro – UFRRJ, Seropédica, RJ, Brasil

²Department of Ecosystem and Public Health, Faculty of Veterinary Medicine, University of Calgary, Calgary AB, Canada

³Universidade Estácio de Sá, Campus Vargem Pequena, Rio de Janeiro, RJ, Brasil

Received July 2, 2013

Accepted July 17, 2013

Abstract

Canine otoacariasis, or otodectic mange, is a common parasitic disorder of dogs' ear canals caused by the mite *Otodectes cynotis*. Infestation can be detected through diverse protocols of varying sensitivity. We evaluated the use of video otoscopy in comparison with conventional otoscopy and cerumen examination under a microscope for diagnosing *O. cynotis* in dogs. Thirty-five dogs were evaluated bilaterally for the presence of ear mites, using a veterinary otoscope (Gowlands[®]), a video otoscope (Welch Allyn[®]) and the gold-standard technique of examination of swab-collected cerumen under a microscope. Each ear was considered to represent one sample, and 69 ears were examined, since one dog presented with one completely stenotic ear canal. Ear mites were diagnosed in 59.42% (41/69) through video otoscopy. The same 41 infested ear canals were detected by means of cerumen examination under a microscope, whereas conventional otoscopy was able to diagnose mites in only 39.13% (27/69). This difference was statistically significant ($p < 0.001$). Video otoscopy proved to be superior to conventional otoscopy, and equivalent to the gold standard for detection of *O. cynotis* in canine ear canals, and should be recommended for controlled trials on drug efficacy for treatment of canine otoacariasis.

Keywords: Diagnosis, *Otodectes cynotis*, ear mites, video otoscopy.

Resumo

A sarna otodéctica ou otoacariase canina é uma doença parasitária comum em cães causada pelo ácaro *Otodectes cynotis*. A infestação no conduto auditivo dos animais pode ser diagnosticada através de diversos protocolos com diferentes sensibilidades. Avaliamos o uso da video otoscopia comparada à otoscopia convencional e à observação do cerumen sob microscópio, no diagnóstico de *O. cynotis* em cães. Trinta e cinco cães foram avaliados bilateralmente para a presença de ácaros através do uso de um otoscópio veterinário (Gowlands[®]), um vídeo otoscópio (Welch Allyn[®]) e pela técnica padrão, que é o exame microscópico do cerumen coletado por um "swab". Cada orelha foi considerada uma unidade, sendo que foram examinadas 69 orelhas, pois um cão apresentou o conduto auditivo completamente estenosado. Os ácaros foram detectados pela video otoscopia em 59.42% (41/69) dos condutos. Os mesmos 41 infestados foram diagnosticados através do exame do cerumen sob microscopia óptica, enquanto a otoscopia convencional identificou os parasitos em apenas 39.13% (27/69) das orelhas. A diferença foi estatisticamente significativa ($p < 0,001$). A video otoscopia provou ser superior a otoscopia convencional para o diagnóstico do ácaro *O. cynotis* nos condutos auditivos de cães e deve ser recomendada para ensaios controlados de eficácia de medicamentos para o tratamento da otocaríase canina.

Palavras-chave: Diagnóstico, *Otodectes cynotis*, ácaros de orelha, vídeo otoscopia.

Otoacariasis, or otodectic mange, is a common parasitic otopathy caused by the psoroptid mite *Otodectes cynotis* (Hering, 1838), which inhabits the ear canals of different carnivore species, especially dogs and cats. This parasite is very active and contagious, and spends its entire life cycle inside the host's ear

canal (SWEATMAN, 1958). Infested animals show discomfort and intense itching, and most commonly develop otitis externa characterized by vertical and horizontal canal erythema and a dark brown, ceruminous otic exudate (CURTIS, 2004).

Canine otoacariasis is usually diagnosed by combining the animal's history and physical examination. This may include: 1) conventional otoscopy, through which parasite movements inside the ear canal can be observed by means of a magnifier; 2) a roll smear of ceruminous exudate, collected using a swab

*Corresponding author: Clarissa Pimentel de Souza
Universidade Federal Rural do Rio de Janeiro – UFRRJ, BR 465, Km 7 PSA,
CEP 23890-000, Seropédica, RJ, Brasil
e-mail: clarissaps@globo.com

or ear curette and examined under an optical microscope; or 3) examination of ear-flush material under a stereomicroscope (MANSFIELD, 1988; GOTTHELF, 2004).

Examination of swab-collected cerumen is considered to be the gold-standard diagnostic technique, but it requires use of a microscope for it to be applied (SOUZA et al., 2004). However, use of swab collection is not recommended in controlled trials testing the efficacy of miticidal drugs. This is because this technique relies on active removal of mites and their eggs along with the cerumen and could bias the results, both in treated and in untreated groups. Instead, otoscopy or video otoscopy should be the preferred reference diagnostic method for *O. cynotis* in controlled drug trials, given that these methods hardly remove any cerumen from the ear canals.

Conventional otoscopy is commonly preferred in general practice. This diagnostic tool does not remove exudates from the ear canal and therefore has been used as a diagnostic tool in studies on drug efficacy against *O. cynotis* in dogs (SOUZA et al., 2006a, b).

Video otoscopy has emerged as a practical and effective tool for diagnosing and managing otitis externa and media, since it has several advantages over conventional otoscopy (ANGUS; CAMPBELL, 2001). The superior optics of the video otoscope provide a high degree of magnification, thus enabling better viewing and detailed resolution of the ear canal and tympanic membrane. The magnified image on a monitor is generally considered to be far superior to the view obtained through a handheld otoscope (COLE, 2004; MILLER, 2013). To our knowledge, there are no studies in the literature with regard to use of video otoscopy as a diagnostic tool for parasitic disorders of the ear tract of dogs.

The objective of this study was to compare video otoscopy with conventional otoscopy and with the gold standard technique, in order to validate it as a diagnostic tool for canine otocariasis.

Thirty-five dogs of both sexes and different ages that did not present any ear disorders were examined. Thirty of them were Beagle dogs from a kennel maintained in the Department of Animal Parasitology, Universidade Federal Rural do Rio de Janeiro. The other five dogs included: one Pit Bull, one Labrador retriever, one Teckel and two mixed-breed dogs that had been admitted to the Clinic School of Veterinary, Universidade Estácio de Sá. The animals were initially examined bilaterally by a qualified observer for the presence of *O. cynotis* mites through video otoscopy using a video otoscope (Welch Allyn® - Videopath Veterinary Imaging System). Then, all the animals were examined through conventional otoscopy with the aid of an otoscope with veterinary cones (Gowlands®), by a second trained blinded observer. The otoscope cone was changed after examining each ear when conventional otoscopy was performed. Also, the video otoscope was wiped clean between each ear examination, using gauze moistened with isopropyl alcohol.

In order to visually assess the ear canals, the dogs were positioned seated on the examination room table and were evaluated by the observer, who stood laterally to the animals' bodies. The observer evaluated each ear canal for 30 seconds: 15 seconds with each equipment. The criterion for diagnosing infestation was observation of moving mites. No chemical containment was necessary for performing any of the abovementioned procedures.

Afterwards, the gold standard technique was performed by a third blinded person. A small amount of cerumen was collected using a cotton swab from each ear canal of all the dogs and was examined as a rolled smear under a microscope, to confirm the infestation.

Each ear canal was considered to be one sample. Sixty-nine ears were evaluated, since one dog presented one completely stenotic ear canal.

The validity and reproducibility of video otoscopy, in comparison with the gold standard technique, were evaluated as described by Pereira (2002).

The chi-square and Fisher's exact tests were used to determine whether there was any statistically significant difference between video otoscopy and otoscopy.

All the dogs enrolled in the study that tested positive for ear mites were naturally infested. This study was conducted in compliance with the principals of good clinical practice.

Among the 69 ears examined, *O. cynotis* mites were diagnosed in 59.42% (41/69) through video otoscopy. The same 41 infested ear canals were detected by the cerumen examination under the microscope (Table 1, Figure 1).

Since the results achieved through video otoscopy were the same as the results obtained through the gold standard test, the techniques were equivalent. Therefore, the sensitivity and specificity of video otoscopy were 100%, as well as the positive predictive value and negative predictive value. The reproducibility, determined through the kappa coefficient of agreement, between the two techniques was $k = 1$, i.e. it was considered perfect.

Table 1. Number of ear canals positive or negative for presence of the ear mite *Otodectes cynotis* through video otoscopy and the rolled smear from swab-collected cerumen examined under a microscope.

Video otoscopy	Examination of swab-collected cerumen		
	Positive	Negative	Total
Positive	41	0	41
Negative	0	28	28
Total	41	28	69

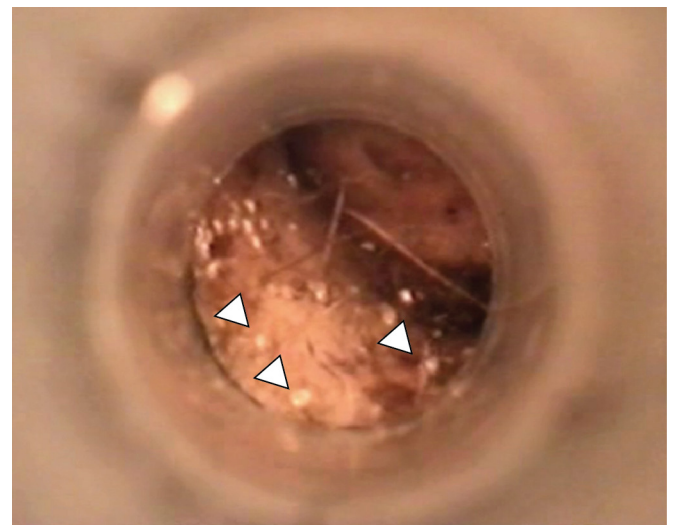

Figure 1. Observation of *Otodectes cynotis* mites (arrows) inside a dog ear canal through video otoscopy.

Table 2. Number of ear canals positive or negative for presence of the ear mite *Otodectes cynotis* through video otoscopy and conventional otoscopy.

Video otoscopy	Conventional otoscopy		Total
	Positive	Negative	
Positive	27	14	41
Negative	0	28	28
Total	27	42	69

On the other hand, conventional otoscopy was able to detect *O. cynotis* in only 39.13% (27/69). Thus, mites were observed in 14 ears (20.29%) solely by means of video otoscopy, thereby showing its superiority ($p < 0.001$) for diagnosing otoacariasis in naturally infested dogs. Table 2 shows these results.

Conventional otoscopy is a practical technique that saves a considerable amount of time during examination, but it may not be sufficient in certain cases (COLE, 2004; GRIFFIN, 2006). Some authors have demonstrated that otoscopy has high specificity, but low sensitivity for diagnosing canine otoacariasis, in comparison with examination of rolled smears from cerumen collection (SOUZA et al., 2004).

Our results confirm that conventional otoscopy is also inferior to video otoscopy. The superiority of video otoscopy arises because this technique involves inserting a very small camera into the ear, so that the ear canal appears as a clear, detailed, real-time image on a video monitor, in which mite movement can be clearly seen. The intense light source brightly illuminates the ear and aids in viewing the structures in the ear canal. (COLE, 2004; GRIFFIN, 2006).

In conclusion, video otoscopy was proven to be superior to conventional otoscopy for detection of *O. cynotis* mites in canine ear canals. It should be recommended for trials on drug efficacy for treatment of canine otoacariasis, since the gold standard diagnostic test is not indicated for such purposes.

Acknowledgements

We gratefully thank Mr. Kenneth Hampton for proof-reading the manuscript prior to submission.

References

Angus JC, Campbell KL. Uses and indications for video-otoscopy in small animal practice. *Vet Clin North Am Small Anim Pract* 2001; 31(4): 809-828. PMID:11487956.

Cole LK. Otoscopic evaluation of the ear canal. *Vet Clin North Am Small Anim Pract* 2004; 34(2): 397-410. PMID:15062615. <http://dx.doi.org/10.1016/j.cvsm.2003.10.004>

Curtis CF. Current trends in the treatment of *Sarcoptes*, *Cheyletiella* and *Otodectes* mite infestations in dogs and cats. *Vet Dermatol* 2004; 15(2): 108-114. PMID:15030559. <http://dx.doi.org/10.1111/j.1365-3164.2004.00362.x>

Gotthelf LN. *Small Animal Ear Diseases: an illustrated guide*. 2nd ed. Philadelphia: W. B. Saunders; 2004. PMID:15062620.

Griffin CE. Otitis techniques to improve practice. *Clin Tech Small Anim Pract* 2006; 21(3): 96-105. PMID:16933476. <http://dx.doi.org/10.1053/j.ctsap.2006.05.002>

Mansfield PD. Preventive ear care for dogs and cats. *Vet Clin North Am Small Anim Pract* 1988; 18(4): 845-858. PMID:3264959.

Miller WH, Griffin CE, Campbell KL. *Muller and Kirk's Small Animal Dermatology*. 7th ed. St. Louis: Elsevier; 2013.

Pereira MG. *Epidemiologia Teórica e Prática*. Rio de Janeiro: Guanabara Koogan; 2002.

Souza CP, Scott FB, Pereira MJS. Validity and reproducibility of otoscopy and pinna pedal reflex on the diagnostic of *Otodectes cynotis* infestation in dogs. *Rev Bras Parasitol Vet* 2004; 13(3): 111-114.

Souza CP, Correia TR, Melo RMPS, Verocai GG, Castro DS, Cavalcanti MCH, et al. Eficácia acaricida do tiabendazol sobre *Otodectes cynotis* (Hering, 1838) em cães. *Rev Bras Parasitol Vet* 2006a; 15(4): 143-146. PMID:17196116.

Souza CP, Verocai GG, Correia TR, Melo RMPS, Cavalcanti MCH, Scott FB. Eficácia do diazinon em uma formulação de uso otológico no tratamento da sarna otodécica em cães. *Parasitol Latinoam* 2006b; 61(3-4): 176-178.

Sweatman GK. Biology of *Otodectes cynotis*, the ear canker mite of carnivores. *Can J Zool* 1958; 36(6): 849-862. <http://dx.doi.org/10.1139/z58-072>