



Revista Brasileira de Cirurgia
Cardiovascular/Brazilian Journal of
Cardiovascular Surgery

ISSN: 0102-7638

revista@sbccv.org.br

Sociedade Brasileira de Cirurgia
Cardiovascular

Nuncio VACCARINO, Guillermo; NACINOVICH, Francisco; PICCININI, Fernando;
MAZZETTI, Hector; SEGURA, Eliseo; NAVIA, Daniel

Pacemaker endocarditis: approach for lead extraction in endocarditis with large
vegetations

Revista Brasileira de Cirurgia Cardiovascular/Brazilian Journal of Cardiovascular Surgery,
vol. 24, núm. 4, outubro-diciembre, 2009, pp. 570-573

Sociedade Brasileira de Cirurgia Cardiovascular
São José do Rio Preto, Brasil

Disponível em: <http://www.redalyc.org/articulo.oa?id=398941873020>

- Como citar este artigo
- Número completo
- Mais artigos
- Home da revista no Redalyc

redalyc.org

Sistema de Informação Científica

Rede de Revistas Científicas da América Latina, Caribe, Espanha e Portugal

Projeto acadêmico sem fins lucrativos desenvolvido no âmbito da iniciativa Acesso Aberto

Pacemaker endocarditis: approach for lead extraction in endocarditis with large vegetations

Endocardite em marca-passo: abordagem na extração do cabo-eletrodo em endocardite com grandes vegetações

Guillermo Nuncio VACCARINO¹, Francisco NACINOVICH², Fernando PICCININI¹, Hector MAZZETTI³, Eliseo SEGURA¹, Daniel NAVIA⁴

RBCCV 44205-1133

Abstract

The presence of large lead vegetations poses additional difficulties for explantation because many methods cannot be used due to the potential hazard of embolism. We report two patients with large vegetation on the ventricular lead due to endocarditis and one of them with an atrial septal defect associated. It was applied a combined technique of transvenous lead removal and sternotomy with cardiopulmonary bypass for the complete removal of pacemaker wires. This procedure resolved the pacemakers endocarditis safely and subsequently a new transvenous device was placed on the opposite site.

Descriptors: Endocarditis. Endocarditis, bacterial. Pacemaker, artificial.

Resumo

A presença de grande crescimento vegetativo no eletrodo do marca-passo impõe dificuldades adicionais para a sua extração, pois alguns métodos não podem ser aplicados pelo risco potencial de embolismo. Reportamos dois pacientes com grande crescimento vegetativo no eletrodo ventricular, devido a endocardites, um deles com comunicação intraventricular associada. Foi aplicada uma técnica combinada de extração de eletrodo transvenosa e esternotomia com circulação extracorpórea para remoção completa dos cabos do marca-passo. Este procedimento resolveu a endocardite de marca-passo de maneira segura e, subsequentemente, foi colocado um novo dispositivo intravenoso no lado oposto.

Descritores: Endocardite. Endocardite bacteriana. Marca-Passo Artificial.

INTRODUCTION

Infections involving implantable electrophysiologic cardiac devices are increasing due to the wide use of these implants all over the world. It causes severe morbidity and mortality outcomes and requires complete device replacement [1]. Several studies of pacemaker endocarditis strongly support the complete removal of the device, and the availability of technology that allows the extraction of the device by percutaneous route has facilitated the non-operative removal [2]. Sometimes, such approach is

not possible to perform. The presence of large lead vegetations or a septal atrial defect poses additional difficulties for explantation as many methods cannot be used because the potential hazard of embolism. Besides this, the procedure is not 100% effective and it could fail. In a few cases, combined techniques (transvenous lead removal and by sternotomy with cardiopulmonary bypass) are necessary [3].

We described both patients with large vegetation on the ventricular lead due to endocarditis and one of them with an atrial septal defect associated.

1. Cardiovascular Surgeon; Staff of Cardiovascular Surgery Department.
2. Infectologist; Chief of Infectious Disease Department.
3. Vascular Surgeon; Staff of Cardiovascular Surgery Department.
4. Cardiovascular Surgeon; Chief of Cardiovascular Surgery Department.

This study was carried out at Cardiovascular Institute of Buenos Aires – Buenos Aires, Argentina.

Correspondence address:

Guillermo Nuncio Vaccarino - Blanco Encalada 1543. Buenos Aires, Argentina. CP: 1430.

E-mail: guillermovaccarino@yahoo.com.ar

Article received on May 14th, 2009
Article accepted on November 23th, 2009

CASES REPORT

Case 1

We present a 62-year-old male patient with a VVI pacemaker due to an episode of sudden death eight years before; the patient was referred to our institution and we ignore the primary indication for the pacemaker. Due to spontaneous pocket dehiscence, the generator was removed, the electrodes left in place and a new device was implanted, these procedures were performed in another institution. Five months later, he started with fever and chills, and antibiotics were given several times with transitory recovery. All sets of blood cultures taken previously were negative.

On February 2005 (three months after the first episode of fever and chills), he was referred to our institution due to an ischemic stroke confirmed by CT scan, with ad-integrum recovery. Chest-X-ray showed abnormal lead implantation. Transesophageal echocardiography (TEE) verified vegetations on the pacemaker leads (1 x 2.5 mm) and positioned through an atrial septal defect on the left apex; tricuspid valve was not affected. Ventilation/perfusion study revealed a high probability of pulmonary embolism. Three sets of blood cultures were taken and antibiotic therapy with vancomycin and cefepime was started. Laboratory reported hematocrit 31%, leucocytes 9800 g/l, sedimentation rate 20 mm, C-reactive protein 26.2 mg/dl and a negative rheumatoid factor.

We decided pacemaker lead removal by surgical treatment due to the risk of obstruction to main stem of pulmonary artery. The electrodes were removed directly by sternotomy with cardiopulmonary bypass. This approach was decided on the basis of vegetations size. During surgery, simple pull back of the electrodes from the right atrium did not allowed the complete extraction, requiring a simultaneous percutaneous procedure. During surgery we corroborated that ventricular lead was placed on the left side of the heart through an atrial septal defect, closed with a patch of autologous pericardium (Figure 1).

The node disease was characterized by the diagnosis of arrhythmia. Blood and leads cultures were both negative. Ten days after surgery, a new device was placed transvenously on the opposite side and the patient was discharge from hospital on outpatient parenteral antibiotic therapy, with 6 weeks of treatment. Currently, the patient presents a good clinical status and has no evidence of relapses.

Case 2

We present a 61-year-old woman with dilated myocardiopathy due to Chagas's disease who needed a DDD pacemaker in the year 2000. In November 2004, she presented with fever and chills and, apparently, recurrent

episodes of respiratory infections. Blood cultures were always negative and several antibiotic treatments were administered with transitory recovery.

In March 2005, she was admitted to hospital due to a new episode of fever and chills. TEE was performed and vegetation (40 x 9.7 mm) on pacemaker electrode was found. Laboratory data showed: hematocrit 30%, leucocytes 12700 g/l and acute renal failure which required hemodialysis. Four sets of blood culture were negative. Vancomycin and cefepime was started. Transvenous pacemaker lead removal was contraindicated in this case due to the size of the vegetation. A sternotomy with cardiopulmonary bypass was performed and the electrodes were extracted with a large vegetation (Figure 2), requiring a simultaneous percutaneous procedure because there were fibrotic adherences between the subclavian vein and the wires. Tricuspid valve was not affected. She needed vasoconstrictor drugs 24 hours after surgery due to vasoplegia. *Staphylococcus aureus* meticillin-sensitive growth from the cultures of the electrodes and vegetation were found.

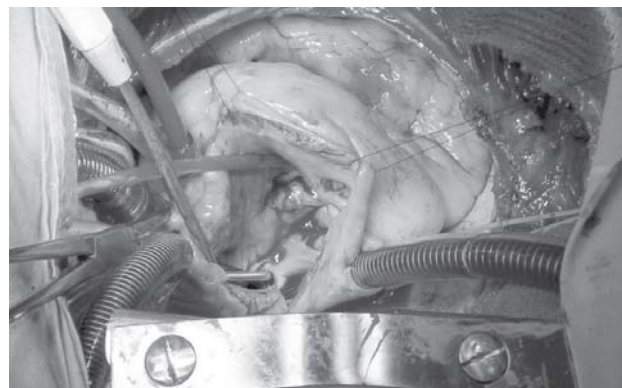

Fig. 1 - Note the location of the pacemaker ventricular lead crossing the interauricular septal defect

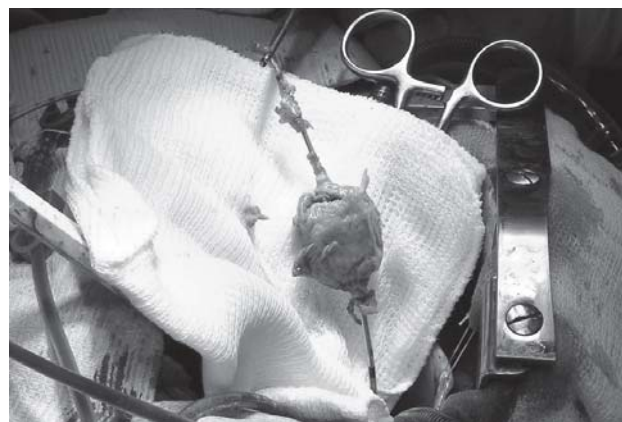

Fig. 2 - There is a large vegetation attached to the ventricular lead into the right atrium without affection of the tricuspid valve

Antibiotics were replaced by cefazolin and twelve days after a new device was placed transvenously on the opposite side. Five days after that procedure the patient was discharge on outpatient parenteral antibiotic therapy, and completed 6 weeks of treatment. Currently, the patient presents with a good clinical status; she is under chronic hemodialysis treatment and has no evidence of relapses.

DISCUSSION

The reported incidence of infection of the permanent system is between 0.3% and 12.6%. This may involve infection of the generator pocket or on the electrodes and may be associated with bacteraemia (1%-3%), with or without concomitant infective endocarditis. The mortality reported is around 35% [1].

Risk factors for pacemaker systems endocarditis include chronic conditions such as diabetes mellitus, malignancies, immunosuppressive therapy, and local factors related to the pacing system, such as erosion of the pacemaker pouch and the number of previously inserted leads [2]. Voet et al. [4] reported that medical treatment has been successfully used in some cases, but there is increasing evidence that the entire pacing system should be removed to achieve complete infection eradication.

Positive blood culture results have been found in 80 to 100% of pacemaker-related endocarditis. Del Rio et al. [3] have found that the most frequently detected causative microorganisms were *Staphylococci* 78% (coagulase-negative *Staphylococci* 48%, *S. aureus* 29%) and *Streptococci viridans* 6%.

The simplest method for pacemaker lead extraction is direct, gentle manual traction; but it has many complications (tricuspid valve tears, damage of the right ventricular apex, arrhythmias). Intravascular approaches using wire loop snares, hook-tipped wires, basket retrievers and grasping forceps have been described, but their use commonly results in disruption of the lead and complications associated [5].

Timing from pacemaker implantation to diagnosis of endocarditis is another variable that may favor surgical removal of the electrode system using cardiopulmonary bypass, after 12 months from implantation the electrodes are attached to the right endocardium and are embedded in a dense fibrotic plaque, making electrode removal by direct traction dangerous [6].

With transthoracic echocardiography, Klug et al. [7] observed vegetations in 30% of patients compared with 94% using transesophageal echocardiography. They managed these patients depending on the length of the vegetations: percutaneous technique when less than 10 mm long and on pump cardiac surgery when longer than 10mm.

Miralles et al. [8] consider a surgical approach with sternotomy to be the safest method when leads have large vegetations. Despite the potential risks associated with operation, the risk of death from sepsis or pulmonary embolism is higher if the leads are left in place. When cardiopulmonary bypass needs to be avoided, the electrodes can be removed through a purse string in the right atrium, but it is very difficult to remove all material successfully without detachment of vegetations or substantial blood loss. Anatomical atrial septal defect is a rare association with pacemaker endocarditis; we did not find any data reporting it.

Pulmonary embolism may occur frequently before and after percutaneous removal: Klug et al. [7] reported pulmonary embolism in 30% of patients after percutaneous removal. Septic embolization to the brain is a rare complication and perhaps in our patient was associated with the presence of the atrial septal defect.

Mortality factors for pacemaker endocarditis were described by Massoure et al. [9]. Complete removal of the device is required and associated with a favorable outcome. There are two options for pacing after removal, abdominal pacemaker or transvenous permanent pacemaker. In our experience we preferred to insert the new device transvenously in the contralateral site ten days after the extraction of the infected pacemaker. In sixty consecutives cases presented by Massoure et al. [9] the new permanent pacing was implanted on average five days after extraction.

The management presented for Arnoni et al. [10] in four cases with pacemaker endocarditis and large vegetations included removal of the all pacing sistem via full sternotomy and cardiopulmonary bypass, implantation of the new abdominal pacemaker and four weeks of intravenous antibiotic therapy.

REFERENCES

1. Arber N, Pras E, Copperman Y, Schapiro JM, Meiner V, Lossos IS, et al. Pacemaker endocarditis: report of 44 cases and review of the literature. *Medicine*. 1994;73(6):299-305.
2. Harcombe AA, Newell SA, Ludman PF, Wistow TE, Sharples LD, Schofield PM, et al. Late complications following permanent pacemaker implantation or elective unit replacement. *Heart*. 1998;80(3):240-4.

-
3. Del Río A, Anguera I, Miró JM, Mont L, Fowler VG Jr, Azqueta M, et al. Surgical treatment of pacemaker and defibrillator lead endocarditis: the impact of electrode lead extraction on outcome. *Chest*. 2003;124(4):1451-9.
 4. Voet JG, Vanderkerckhove YR, Muyldermans LL, Missault LH, Matthys JL. Pacemaker lead infection: report of three cases and review of the literature. *Heart*. 1999;81(1):88-91.
 5. Ruttman E, Hangler HB, Kilo J, Höfer D, Müller LC, Hintringer F, et al. Transvenous pacemaker lead removal is safe and effective even in large vegetations: an analysis of 53 cases of pacemaker lead endocarditis. *Pacing Clin Electrophysiol*. 2006;29(3):231-6.
 6. Horstkotte D, Follath F, Gutschik E, Lengyel M, Oto A, Pavie A, et al. Guidelines on prevention, diagnosis and treatment of infective endocarditis executive summary; the task force on infective endocarditis of the European Society of Cardiology. *Eur Heart J*. 2004;25(3):267-76.
 7. Klug D, Balde M, Pavin D, Hidden-Lucet F, Clementy J, Sadoul N, et al. Risk factors related to infections of implanted pacemakers and cardioverter-defibrillators: results of a large prospective study. *Circulation*. 2007;116(12):1349-55.
 8. Miralles A, Moncada V, Chevez H, Rodriguez R, Granados J, Castells E. Pacemaker endocarditis: approach for lead extraction in endocarditis with large vegetations. *Ann Thorac Surg*. 2001;72(6):2130-2.
 9. Massoure PL, Reuter S, Lafitte S, Laborderie J, Bordachard P, Clementy J, et al. Pacemaker endocarditis: clinical features and management of 60 consecutive cases. *Pacing Clin Electrophysiol*. 2007;30(1):12-9.
 10. Arnoni AS, Castro Neto J, Arnoni RT, Almeida AFS, Abdulmassih Neto C, Dinkhuysen JJ, et al. Endocardite infecciosa: 12 anos de tratamento cirúrgico. *Rev Bras Cir Cardiovasc*. 2000;15(4):308-19.