



Revista Brasileira de Cirurgia  
Cardiovascular/Brazilian Journal of  
Cardiovascular Surgery

ISSN: 0102-7638

revista@sbccv.org.br

Sociedade Brasileira de Cirurgia  
Cardiovascular

Rotatori Novaes, Fernando; Pinho Navarro, Tulio; de Castro Bernardes, Rodrigo; Roquete  
Reis Pinto, Fernando Antonio; Moreira Lima, Luiz Cláudio; Lentz da Silveira Monteiro,  
Ernesto; Perpétua Medeiros, Carla Patrícia

Results of Castro Bernardes intraluminal ring in surgery for ascending aortic aneurysms  
and dissections

Revista Brasileira de Cirurgia Cardiovascular/Brazilian Journal of Cardiovascular Surgery,  
vol. 28, núm. 2, abril-junio, 2013, pp. 176-182

Sociedade Brasileira de Cirurgia Cardiovascular  
São José do Rio Preto, Brasil

Available in: <http://www.redalyc.org/articulo.oa?id=398941889005>

- How to cite
- Complete issue
- More information about this article
- Journal's homepage in redalyc.org

redalyc.org

Scientific Information System

Network of Scientific Journals from Latin America, the Caribbean, Spain and Portugal

Non-profit academic project, developed under the open access initiative

# Results of Castro Bernardes intraluminal ring in surgery for ascending aortic aneurysms and dissections

**Resultados do anel intraluminal de Castro Bernardes nas cirurgias de aneurismas e dissecções da aorta ascendente**

Fernando Rotatori Novaes<sup>1</sup>, Tulio Pinho Navarro<sup>2</sup>, Rodrigo de Castro Bernardes<sup>3</sup>, Fernando Antonio Roquete Reis Pinto<sup>4</sup>, Luiz Cláudio Moreira Lima<sup>4</sup>, Ernesto Lentz da Silveira Monteiro<sup>4</sup>, Carla Patrícia Perpétua Medeiros<sup>5</sup>

DOI: 10.5935/1678-9741.20130026

RBCCV 44205-1458

## Abstract

**Objective:** To demonstrate surgical results using Castro Bernardes intraluminal ring in ascending aorta surgery, instead of conventional suture.

**Methods:** 95 patients underwent ascending aorta surgery from December 2008 to April 2011 at Madre Tereza Hospital (Belo Horizonte, MG, Brazil), using Castro Bernardes intraluminal ring instead of conventional suture of the aorta.

**Results:** Ninety five patients underwent ascending aorta surgery with Castro-Bernardes intraluminal ring. Thirty patients presented acute dissection and 65 aneurism. Overall postoperative mortality was 15.78% (15/95). Nine patients in 15 (60%) died due to acute type A dissection. For acute type A dissection, mortality was 30% and for aneurism mortality was 9.23%. The intraluminal ring was inserted in distal position in 89 patients and in proximal and distal position in 6 patients. Mortality was related to Bentall & De Bono or Cabrol associated

techniques. Average extracorporeal circulation time was 57.4 minutes and average aortic cross-clamping time was 37 minutes.

**Conclusion:** The use of Castro Bernardes intraluminal ring in ascending aortic surgery avoiding conventional suture reduces extracorporeal circulation time and aortic cross-clamping time, improving surgical results. This approach simplifies ascending aortic surgery whether the disease is type A dissection or aneurysm, and may be considered a good alternative technique.

**Descriptors:** Aneurysm, dissecting. Aortic aneurysm. Blood vessel prosthesis.

## Resumo

**Objetivo:** Demonstrar os resultados do uso do anel intraluminal de Castro Bernardes no tratamento cirúrgico dos aneurismas e dissecções da aorta ascendente.

**Métodos:** Foram avaliados 95 pacientes submetidos a

1. Head of the Cardiac Surgery Unit of the Montes Claros/MG public hospital (Santa Casa), Montes Claros, MG, Brazil.
2. Medical Doctor. Coordinator, Unit of Vascular and Endovascular Surgery, Hospital das Clínicas, Federal University of Minas Gerais, Belo Horizonte, MG, Brazil.
3. Head of the Cardiovascular Unit of the Instituto do Coração (Heart Institute) of the Madre Teresa Hospital, Belo Horizonte, MG, Brazil.
4. Member of the cardiovascular surgery team of the Madre Tereza Hospital, Belo Horizonte, MG, Brazil.
5. Undergraduate student of Medical School at the State University of Montes Claros (UNIMONTES), Belo Horizonte, MG, Brazil.

MG, Brazil in a partnership between the State University of Montes Claros (UNIMONTES) and Madre Tereza Hospital, Belo Horizonte, MG, Brazil.

Correspondence address:

Fernando Rotatori Novaes

Cardiovascular Surgeon of the Montes Claros/MG Public Hospital – Santa Casa Rua Londres, 211 – Ibituruna District – Montes Claros, MG, Brazil

Zip code: 39408-111

E-mail: fernandorotatori@yahoo.com.br

Work carried out in the Public Hospital – Santa Casa – in Montes Claros,

Article received on August 8<sup>th</sup>, 2012

Article accepted on March 7<sup>th</sup>, 2013

#### Abbreviations, Acronyms & Symbols

CABG	Coronary artery bypass grafting
ECC	Extracorporeal circulation

cirurgia de aorta ascendente, no período de dezembro de 2008 a abril de 2011, no Hospital Madre Teresa (Belo Horizonte, MG, Brasil), nos quais foi utilizado anel intraluminal de Castro Bernardes, ao invés de sutura convencional na aorta.

**Resultados:** A mortalidade pós-operatória geral foi de 15,78% (15 pacientes em 95). Dos óbitos, 60% (nove pacientes) foram por dissecação aguda tipo A. Do total de 95 pacientes operados, 30 apresentavam dissecação aguda tipo A, com mortalidade de 30% e 65 pacientes apresentavam aneurismas de aorta ascendente, com mortalidade de 9,23%. Utilizou-se o anel em posição distal em 89 pacientes e, em posições proximal

## INTRODUCTION

The most common diseases of the ascending aorta that require intervention are aneurysms and dissections, associated or not with valve and coronary insufficiency [1].

Aneurysms can involve the aortic root and the sinuses of Valsalva (annuloaortic ectasia) or the ascending aorta above the coronary ostia (supra-coronary aneurysm) [1]. Chronic dissections present behaviour similar to that of aneurysms [2]. Acute dissections of the ascending aorta can extend to the aortic arch and supra-aortic branches, and/or to the descending aorta and intercostal, visceral and iliac branches.

The incidence of aneurysms of the thoracic aorta is estimated at 10.4 cases per 100,000 people/year [3] and for acute dissections it is 10 to 20 per 1,000,000 people/year [4]. The average age in the diagnosis ranges from 59 to 69 years old, with a predominance of men at a frequency two to four times greater than in women. Around 50% to 60% of aneurysms of the thoracic aorta compromise the ascending aorta, 30% to 40% the descending aorta, 10% the aortic arch and 10% the thoracoabdominal portion [5].

In acute dissections that involve the ascending aorta, surgical intervention should be immediate and has the aims of preventing rupture and death by cardiac tamponade, correcting aortic regurgitation when present, preventing myocardial ischemia, excluding the torn part from the intima and redirecting the flow by the true lumen to the supra-aortic branches and descending aorta [6].

Ascending aorta surgeries can be lengthy with long times of extracorporeal circulation (ECC) and of aortic cross-clamping due to the anatomical complexity of the aortic root, the presence of friable structures of difficult hemostasis, the necessity of approaching the aortic valve by means of plasty or substitution and of reimplantation of the coronary ostia.

Bentall & De Bono [7] described the technique for the correction of the diseases that involve the aortic root, through

e distal, em seis A mortalidade foi maior no grupo de pacientes submetidos a técnica cirúrgica de Bentall & De Bono ou Cabrol, quando comparados àqueles submetidos ao uso de prótese de Dacron, associada ou não à plastia ou troca valvar aórtica. O tempo médio de circulação extracorpórea (CEC) foi de 57,4 minutos e o tempo médio de pinçamento de aorta, 37 minutos.

**Conclusão:** A utilização do anel intraluminal de Castro Bernardes, que evita sutura convencional, foi eficaz em reduzir o tempo de CEC e de pinçamento de aorta e, por conseguinte, de melhorar os resultados pós-operatórios. Essa opção contribuiu para simplificar o tratamento cirúrgico dos aneurismas e dissecações da aorta ascendente e constitui boa alternativa técnica.

**Descritores:** Aneurisma dissecante. Aneurisma aórtico. Prótese vascular.

implant of a valved tube with reimplantation of coronaries. Since then some contributions have been made to its improvement, such as the technique described by Cabrol et al. [1].

The operation requires sutures in friable tissues. This is due to that fact that there may be the need to reinforce the line of suture to prevent bleeding. Frequently, pericardial patches are used as reinforcement, or polytetrafluoroethylene (Teflon) plate and/or biological adhesives such as GRF-gelatin-resorcinol-formaldehyde or Cryolife Bioglu®. This however, implies an increase in the surgical times, in the ECC and the aortic cross-clamping.

The intraluminal prosthesis for the confection of anastomosis without conventional suture in aortic surgeries was proposed in 1978 by Dureau et al. [8] and Ablaza et al. [9] and subsequently, by Lemole et al. [10]. Initially the ring was associated with complications such as: migration, formation of pseudo aneurysms and bleeding. In 1988, Bernardes et al. [11,12] developed an intraluminal ring with a wider and deeper groove, which facilitated its fixing in the aorta, and avoided the complications described above. Their works demonstrated the effectiveness of the use of this ring in the surgical treatment of the aorta at all its levels: ascending, arch, descending, thoracoabdominal and infrarenal, as it allowed rapid and safe anastomosis.

The objective of this study is to demonstrate the results of the use of the Castro Bernardes intraluminal ring in the surgical treatment of the ascending aorta diseases in relation to postoperative mortality, ECC time, aortic cross-clamping time, associated surgical technique and patients' demographic and intraoperative variables of the patients.

## METHODS

A transverse and descriptive study was carried out, obtaining secondary data of patient medical records from Madre Teresa Hospital database (Belo Horizonte, MG, Brazil).

During the period from December 2008 to April 2011, 114 patients with aneurysms and/or dissections of the ascending aorta were operated. The patients that did not use the ring and/or that were submitted to associated surgeries, such as coronary artery bypass grafting (CABG) and aneurysmectomy of the left ventricle were excluded. Ninety-five patients were studied in which the Castro Bernardes intraluminal ring was used without suture.

The variables investigated were: 1) gender; 2) age; 3) postoperative mortality; 4) ECC time; 5) aortic cross-clamping time; 6) associated surgical techniques: isolated use of Dacron

prosthesis, use of Dacron prosthesis with plasty of the aortic valve, use of Dacron prosthesis with substitution of the aortic valve, Bentall & De Bono or Cabrol techniques; 7) complications: migration, formation of pseudo aneurysms and bleeding. A descriptive analysis was carried out of the clinical characteristics using frequency distributions, measures of centre and spread (average and standard deviation).

Femoral cannulation was used in the majority of patients (88.4%), axillary (12.6%) and aortic (5.2%), in some cases two cannulation sites were associated depending on the surgical time and the anatomy of the lesions (Table 1).

This research was approved by the Research Ethics Committee (CEP) of the State University of Montes Claros – UNIMONTES (Montes Claros, MG, Brazil).

Table 1. Preoperative variables.

Variable	n	%
Cardioplegia	95	100
Femoral cannulation	85	89.4
Axillary cannulation	2	2.1
Femoral and axillary cannulation	8	8.4

## RESULTS

Ninety-five patients submitted to ascending aorta surgery were studied, 33 of them (34.37%) were female, average age was 57.5 years-old and the average hospitalization time was 16.6 days (Table 2).

Table 2. Demographic, clinical and surgical variables of the 95 patients submitted to surgery of the ascending aorta at Madre Tereza Hospital (Belo Horizonte, MG, Brazil), from 2008 to 2011.

Variable	n	%
Sex		
Female	33	34.7
Male	62	65.3
Age bracket		
≤40	7	7.3
41 to 50	19	20.0
51 to 60	23	24.2
61 to 70	34	35.7
71 to 80	12	12.6
Mortality		
Survived	80	84.2
Died	15	15.7
Type of condition		
Aneurysm of the ascending aorta	42	44.2
Acute dissection	29	30.5
Chronic dissection	5	5.2
Aneurysm of the ascending aorta and bicuspid valve	14	14.7
Aneurysm of the ascending aorta and chronic dissection	4	4.2
Aneurysm of the ascending aorta and acute dissection	1	1.0
Use of the ring		
Distal ring	89	93.6
Proximal and distal ring	6	6.31
Surgical technique		
Isolated Dacron prosthesis	14	14.7
Dacron prosthesis and aortic valve plasty	27	28.4
Dacron prosthesis and aortic valve substitution	15	15.7
Bentall & De Bono	31	32.6
Cabrol	8	8.4

Table 3. Types of surgical techniques of the 95 patients related to ECC and aortic cross-clamping times and mortality.

Variables	Use of isolated Dacron prosthesis n:14 Average	Use of Dacron prosthesis + aortic valve plasty n:27 Average	Use of Dacron prosthesis + aortic valve substitution n: 15 Average	Use of Bentall & De Bono technique n: 31 Average	Use of Cabrol technique n: 8 Average
Extracorporeal circulation time	34.9	65.0	67.7	69.9	86.7
Aortic cross-clamping time	18.2	55.0	50.2	50.0	63.3
Deaths, n (%)	—	2 (7.4%)	2 (13.3%)	6 (19.3%)	5 (62.5%)
Survival, n (%)	14 (100%)	25 (92.2%)	13 (86.6%)	25 (80.6%)	3 (37.5%)

Eight patients were submitted to the Cabrol technique, 31 to the Bentall & De Bono and the remaining 56 to the use of the isolated Dacron either associated with plasty or aortic valve replacement.

The mortality rate was 15.78% (15/95 patients), for the patients with acute dissection the mortality was 30%, and in patients with aneurysm the mortality was 9.23%. The technique used also influenced mortality since it was greater in the cases submitted to the techniques of Cabrol (62.5%), and Bentall & De Bono (19.35%) and only 7.1% when the Dacron was used associated or not with plasty or the substitution of the aortic valve. The ECC and aortic cross-clamping times were lower when the isolated Dacron was used and longer with the more complex techniques such as Cabrol and Bentall & De Bono (Table 3).

Complications such as migration, formation of pseudo aneurysms and bleeding were not reported.

## DISCUSSION

Since DeBakey and Cooley described the first successful surgery for aneurysm of the descending thoracic aorta utilizing prosthesis in 1953, several techniques have arisen with different applications depending on the structures affected [13]. The same author, DeBakey, in 1955, described the first case of dissection of the descending thoracic aorta operated successfully [13].

The complications observed by Dureau et al. [8] and Ablaza et al. [9] with the use of the ring, such as migration, bleeding and formation of pseudo aneurysms were due to the difficulty in fixing the ring to the friable tissues and to the characteristics of the ring they used. The development of the Castro Bernardes ring with a wider and deeper groove, added to the greater experience of the surgical team, practically abolished these complications, which were not observed in any patient of this series [12].

The bicuspid aortic valve is a risk factor for the development of aneurysms and dissections of the ascending aorta [14]. Larson & Edwards [15] observed that dissection

of the ascending aorta occurred nine times more in patients with bicuspid aortic valve than in patients with tricuspid valve. Schmid et al. [16] reported the association of aneurysm of the ascending aorta with bicuspid aortic valve in 35% to 80% of the cases. In the present study, the association of bicuspid aortic valve and ascending aorta diseases was found in 14 of the 95 (14.7%) patients (Table 2).

Studies have demonstrated that the ECC time, the aortic cross-clamping time and age are identified as strong predictors of worst forecast [17], which justifies the concern in reducing these times, through use of the intraluminal ring that allows us to bypass conventional suture.

Prifti et al. [18], on the other hand, reported that the mortality is directly related to the type of condition, being greater in acute dissections than in aneurysms and chronic dissections, to the preoperative clinical conditions such as cardiogenic shock, cerebrovascular accident and kidney failure and to surgical findings, such as cardiac tamponade, aortic arch deficiency, coagulation disorders and friability of the aortic wall [19].

Dissections of the ascending aorta and aneurysms that need surgical treatment remain as challenges to cardiovascular surgeons, due to the anatomy of this region, frequently with involvement of the aortic valve, of the Valsalva sinuses, of the coronary ostia, of the straight tubular portion of the aorta, perhaps extending up to the aortic arch and its branches. The coagulation disorders which are common in these patients, added to the technical difficulties commonly found in carrying out sutures in friable structures and of difficult access, result in increased bleeding, which is a difficult problem to be solved, extension of surgical times, of ECC and cross-clamping of the aorta, with possible catastrophic consequences for these patients.

Trimarchi et al. [19] demonstrated that in patients with type A acute dissection of the aorta, the mortality is higher in the patients that were unstable in the preoperative period (31.4%), if compared with the stable patients (16.7%), defining as unstable the presence of cardiac tamponade, cardiogenic shock, acute kidney failure, cerebrovascular accident, mesenteric ischemia and/or acute myocardial infarction. The

difficulty access of the patients to the reference centres should be remembered, which can increase the interval between diagnosis and surgery, which is crucial, especially in the cases of acute dissections and ruptured aneurysms [20].

The general postoperative mortality in this study was 15.7%, that is, 15 of the 95 patients. In the patients with a diagnosis of aneurysm, the mortality was 9.23% (6 in 65 patients). In the patients with acute dissection, the mortality was 30% (9 in 30 patients). Of the 15 deaths of this series, nine (60%) patients were diagnosed as acute dissection and the remaining six (40%) as aneurysm (Table 4). The techniques of Bentall & De Bono and Cabrol were associated with greater mortality due to the greater gravity of these patients, to disorders of the aortic root and the need to manipulate the aortic valve and coronary sinuses, which is also found in other studies [21]. Of the 15 patients that died, six were operated by the technique of Bentall & De Bono, five by the Cabrol technique, four by the use of a Dacron tubular prosthesis associated or not with aortic valve plasty, which resulted in a mortality of 19.35% (6 in 31 patients) for the Bentall & De Bono technique, 62.5% (5 in 8 patients) for the Cabrol technique and 7.1% (4 in 56 patients) when the Dacron tube was used (Table 4). In the present study the diagnosis of acute dissection led to a tendency to greater mortality in relation to patients with aneurysm. Perhaps with a larger sample this tendency could prove to be statistically significant (chance of error less than 5%).

In the majority of patient femoral cannulation was used due to its practicality, however it was used in conjunction with aortic and axillary cannulation in some cases, depending on the anatomy of the lesions and the necessity of flow in a

determined moment of the surgery. Studies show benefits with the use of axillary cannulation with a reduction of the rate of cerebrovascular accidents in comparison to the retrograde flow that we observe in femoral cannulation that increases the shift of plates at the level of the descending aorta and aortic arch. The cardiovascular surgeon should familiarize him or herself with the use of axillary cannulation, in spite of its technical difficulties.

In this study, the Castro Bernardes intraluminal ring was used in 95 patients out of the total of 114, 89 being in the distal position and 6 in distal and proximal positions. The use of the ring in the proximal position is more difficult in the ascending aorta, due to the anatomical characteristics of the aortic root with the presence of the coronary ostia and the pillars of the aortic valve, its use was reserved for cases in which there is a condition of the aorta above the sinotubular junction. The use of the ring in the distal position is easily handled and of rapid execution (Figures 1 and 2).

Of the six patients where the Castro Bernardes ring in the proximal and distal position was used, none died, probably as they are less complex cases, with no condition of the aortic root, treating only the tubular portion of the ascending aorta, by means of substitution by Dacron straight tubular prosthesis, associated with aortic valve plasty in two cases. It was chosen to employ the Castro Bernardes intraluminal ring without suture whenever possible, because its use is associated with less surgical time, of ECC and of aortic cross-clamping. The ring was not used in 14 patients, because of the impossibility of proper accommodation in the distal portion of the ascending aorta next to the aortic arch, which would result in an unsafe anastomosis, with the risk of the ring working loose.

Table 4. Distribution of patients who died and their demographic, diagnostic characteristics and surgical techniques used.

n	Sex*	Age	Type of condition**	Surgical technique	Position of the ring
1	M	60	ADAA	Dacron prosthesis + aortic valve plasty	Distal
2	M	49	ADAA	Dacron prosthesis + aortic valve plasty	Distal
3	F	35	ADAA	Dacron prosthesis + aortic valve plasty	Distal
4	M	57	ADAA	Bentall & De Bono	Distal
5	M	53	ADAA	Cabrol	Distal
6	M	63	ADAA	Cabrol	Distal
7	M	61	ADAA	Cabrol	Distal
8	F	62	ADAA	Cabrol	Distal
9	M	64	ADAA	Dacron prosthesis + aortic valve plasty	Distal
10	M	70	AAA	Bentall & De Bono	Distal
11	M	71	AAA	Bentall & De Bono	Distal
12	M	46	AAA	Bentall & De Bono	Distal
13	M	42	AAA	Bentall & De Bono	Distal
14	M	57	AAA	Bentall & De Bono	Distal
15	M	40	AAA	Cabrol	Distal

\*F = Female; M = Male.

\*\*ADAA = Acute dissection of the ascending aorta.

AAA = Aneurysm of the ascending aorta.



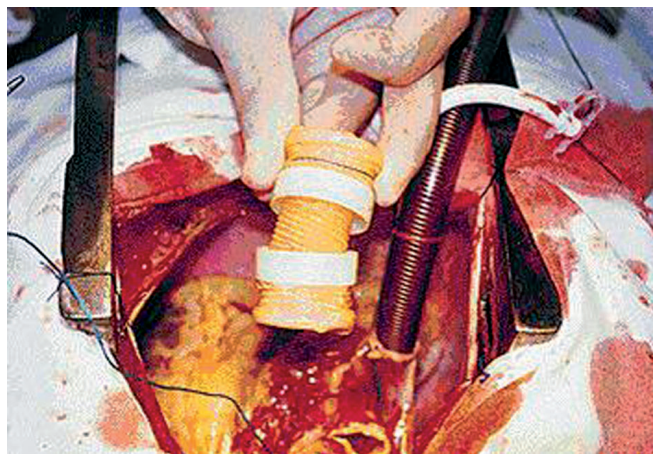

Fig. 1 – Surgical treatment of type A acute dissection of the aorta. Preparation of the intraluminal prosthesis with two rings

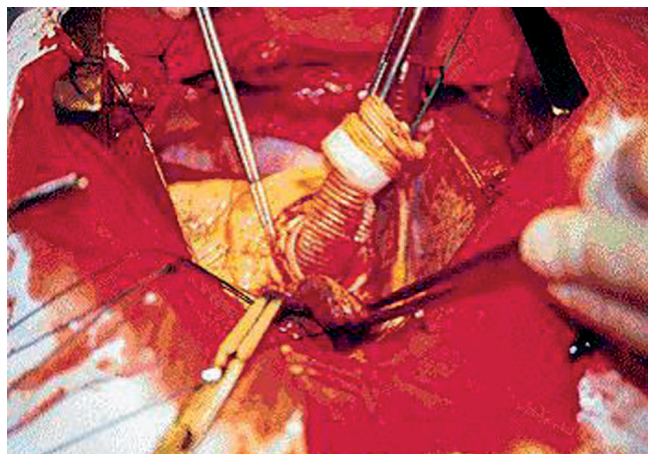

Fig. 2 – Surgical aspect of anastomosed proximal intraluminal ring above the coronary ostia. Distal ring prepared for implant

Studies carried out on patients submitted to surgeries with the employment of the conventional suture technique demonstrated results with ECC and aortic cross-clamping times longer than that observed in the patients of this work, submitted to the use of the intraluminal ring. Hagl et al. [22] in a work analysing the employment of the Bentall & De Bono technique with conventional suture in 142 patients, reported average ECC time of 209 minutes and aortic cross-clamping time of 142 minutes, while in this work an average ECC time of 69.9 minutes and an aortic cross-clamping time of 50 minutes were found, in 31 patients submitted to the same technique with the use of the intraluminal ring in distal anastomosis. A study performed by Gelsomino et al. [21] demonstrated an average ECC time of 198 minutes and an aortic cross-clamping time of 135 minutes, obtained by the analysis of 45 patients submitted to the Cabrol technique with conventional suture. In the present study an average ECC time of 86.7 minutes was observed and of aortic cross-clamping of 63.3 minutes, in eight patients submitted to the same technique with the use of the distal intraluminal ring. These data confirm the reduction of the ECC and aortic cross-clamping times with the use of the ring.

The use of Castro Bernardes intraluminal ring without suture is contributing to simplifying the operation reducing the ECC and cross-clamping time, avoiding sutures in friable tissues, bleeding controlled with difficulty and excessive use of blood products.

The results with the use of the ring have already been demonstrated in previous studies. Wei et al. [23] reported the use of the intraluminal ring without suture in 19 patients, with anastomosis times from 1 to 2 minutes, without bleeding or other complications. Bernardes et al. [11,12] demonstrated in various papers that the intraluminal ring can be used in substitution of conventional suture in all the segments of the aorta with good results, as it is an easy and rapid execution technique with low cost.

## CONCLUSION

It has been demonstrated that the use of Castro Bernardes intraluminal ring without suture in surgeries on the ascending aorta led to a reduction of the ECC and aortic cross-clamping times with consequent improvement in the results of the surgery. It, therefore, constitutes a safe alternative technique which produces good results and it is easy and low costly, which can be performed in centres with few resources.

## REFERENCES

1. Cabrol C, Gandjbakhc I, Pavie A. Surgical treatment of ascending aortic pathology. *J Cardiac Surg.* 1988;3(3):167-80.
2. Coady MA, Rizzo JA, Goldstein LJ, Elefteriades JA. História Natural, patogênese e etiologia dos aneurismas e dissecações da aorta torácica. *Clin Cardiol Am N.* 1999;17(4):836-9.
3. Clouse WD, Hallet JW Jr, Schaff HV, Gayari MM, Ilstrup DM, Melton LJ 3rd. Improved prognosis of thoracic aortic aneurysms: a population-based study. *JAMA.* 1998;280(22):1926-9.
4. Sorensen HR, Olsen H. Ruptured and dissenting aneurysms of the aorta. Incidence and prospects of surgery. *Acta Chir Scand.* 1964;128:644-50.
5. Schmid FX, Bielenberg K, Scheneider A, Haussler A, Keyser A, Birnbaum D. Ascending aortic aneurysm associated with bicuspid and tricuspid aortic valve: involvement and clinical relevance

- of smooth muscle cell apoptosis and expression of cell death-initiating proteins. *Eur J Cardiothorac Surg*. 2003;23(4):537-43.
6. Albuquerque LC, Braile DM, Palma JH, Saadi EK, Almeida RMS, Gomes WJ, et al. Diretrizes para o tratamento cirúrgico das doenças da aorta da Sociedade Brasileira de Cirurgia Cardiovascular. *Rev Bras Cir Cardiovasc*. 2009;24(2 suppl):7-33s.
7. Bentall H, De Bono A. A technique for complete replacement of the ascending aorta. *Thorax*. 1968;23(4):338-9.
8. Dureau G, Villard J, George M, Deliry P, Froment JC, Clermont A. New surgical technique for the operative management of acute dissections of the ascending aorta. Report of two cases. *J Thorac Cardiovasc Surg*. 1978;76(3):385-9.
9. Ablaza SG, Ghosh SC, Grana VP. Use of a ringed intraluminal graft in the surgical treatment of dissecting aneurysms of the aorta. A new technique. *J Thorac Cardiovasc Surg*. 1978;76(3):390-6.
10. Lemole GM, Strong MD, Spagna PM, Karmilowicz NP. Improved results for dissecting aneurysms. Intraluminal sutureless prosthesis. *J Thorac Cardiovasc Surg*. 1982;83(2):249-55.
11. Bernardes RC. Dissecção aguda de aorta. Tratamento cirúrgico precoce com menor agressividade: maior chance de sobrevivência. *Rev Bras Ter Intensiva*. 1996;8(2):68-74.
12. Bernardes RC, Rabelo RC, Reis Filho FAR, Rabelo W, Marino MA, Marino RL. Tratamento cirúrgico das dissecções agudas de aorta tipo B. Técnica da “tromba de elefante” modificada pelo emprego de prótese intraluminal sem sutura. *Rev Bras Cir Cardiovasc*. 1996;11(1):12-7.
13. Kouchoukos NT, Blackstone EH, Doty DB, Hanley FL, Karp RB. *Cardiac surgery*. 3rd ed. Philadelphia: Churchill Livingstone; 2003.
14. Edwards WD, Leaf DS, Edwards JE. Dissecting aortic aneurysm with congenital bicuspid aortic valve. *Circulation*. 1978;57(5):1022-5.
15. Larson EW, Edwards WD. Risk factors for aortic dissection: a necropsy study of 161 cases. *Am J Cardiol*. 1984;53(6):849-55.
16. Schmid FX, Bielenberg K, Schneider A, Haussler A, Keyser A, Birnbaum D. Ascending aortic aneurysm associated with bicuspid and tricuspid aortic valve: involvement and clinical relevance of smooth muscle cell apoptosis and expression of cell death-initiating proteins. *Eur J Cardiothorac Surg*. 2003;23(4):537-43.
17. David TE, Maganti M, Armstrong S. Aortic root aneurysm: principles of repair and long-term follow-up. *J Thorac Cardiovasc Surg*. 2010;140(6 Suppl):S14-9.
18. Prifti E, Bonacchi M, Frati G, Proietti P, Giunti G, Babatasi G, et al. Early and long-term outcome in patients undergoing aortic root replacemcent with composite graft according to the Bentall's technique. *Eur J Cardiothorac Surg*. 2002;21(1):15-21.
19. Trimarch S, Nienaber CA, Rampoldi V, Myrmel T, Suzuki T, Mehta RH, et al; International Registry of Acute Aortic Dissection Investigators. Contemporary results of surgery in acute type A aortic dissection: The International Registry of Acute Aortic Dissection experience. *J Thorac Cardiovasc Surg*. 2005;129(1):112-22.
20. Oliveira JF, Reis Filho FAR, Lima LCM, Monteiro ELS, Martins SA, Faria PEA, et al. Resultados a médio prazo do tratamento cirúrgico da dissecção aguda de aorta tipo A com o emprego de prótese intraluminal. *Rev Bras Cir Cardiovasc*. 2001;16(2):136-40.
21. Gelsomino S, Frassani R, Da Col P, Morocutti G, Masullo G, Spedicato L, et al. A long-term experience with the Cabrol root replacement technique for the management of ascending aortic aneurysms and dissections. *Ann Thorac Surg*. 2003;75(1):126-31.
22. Hagl C, Strauch JT, Spielvogel D, Galla JD, Lansman SL, Squitieri R, et al. Is the Bentall procedure for ascending aorta or aortic valve replacement the best approach for long-term event-free survival? *Ann Thorac Surg*. 2003;76(3):698-703.
23. Wei J, Chang CY, Chuang YC, Sue SH, Lee KC, Tung D. A new vascular ring connector in surgery for aortic dissection. *J Thorac Cardiovasc Surg*. 2009;138(3):674-7.