



Revista Brasileira de Cirurgia  
Cardiovascular/Brazilian Journal of  
Cardiovascular Surgery

ISSN: 0102-7638

revista@sbccv.org.br

Sociedade Brasileira de Cirurgia  
Cardiovascular

Correia Leão, Sydney; Dashwood, Michael R.; Santana de Andrade, Mateus; Nascimento Santos, Nicolas; Lins Leal Teles, Olivia Regina; Batista de Souza, Williasmin; de Andrade Rodrigues, Tania Maria

Analysis of immunostaining and western blotting of endothelin 1 and its receptors in mitral stenosis

Revista Brasileira de Cirurgia Cardiovascular/Brazilian Journal of Cardiovascular Surgery,  
vol. 30, núm. 2, marzo-abril, 2015, pp. 211-218  
Sociedade Brasileira de Cirurgia Cardiovascular  
São José do Rio Preto, Brasil

Available in: <http://www.redalyc.org/articulo.oa?id=398941897012>

- How to cite
- Complete issue
- More information about this article
- Journal's homepage in redalyc.org

redalyc.org

Scientific Information System

Network of Scientific Journals from Latin America, the Caribbean, Spain and Portugal

Non-profit academic project, developed under the open access initiative

# Analysis of immunostaining and western blotting of endothelin 1 and its receptors in mitral stenosis

*Análise da expressão imunohistoquímica e de western blotting da endotelina 1 e seus receptores na estenose mitral*

Sydney Correia Leão<sup>1</sup>, MD; Michael R. Dashwood<sup>2</sup>, PhD; Mateus Santana de Andrade<sup>3</sup>; Nicolas Nascimento Santos<sup>3</sup>; Olivia Regina Lins Leal Teles<sup>3</sup>; Williasmin Batista de Souza<sup>3</sup>; Tania Maria de Andrade Rodrigues<sup>3</sup>, MD; MSc; PhD

DOI 10.5935/1678-9741.20150004

RBCCV 44205-1634

## Abstract

**Introduction:** Rheumatic Fever represents a serious public health problem in developing countries, with thousands of new cases each year. It is an autoimmune disease, which occurs in response to infection by streptococcus A.

**Objective:** The aim of this study was to evaluate the immunolabeling and protein expression for endothelin-1 and 3 (ET-1, ET-3) and its receptors (ETA, ETB) in rheumatic mitral valves.

**Methods:** Immunohistochemistry was used to identify ET-1/ET-3 and ETA/ETB receptors in rheumatic and control mitral valves. Quantitative analysis of immunostaining for ET-1/ET-3 and ETA/ETB receptors was performed. In addition, western blot analysis was carried out to assess protein levels in tissue samples.

**Results:** ET-1 and ETA receptor immunostaining predominated in stenotic valves, mainly associated with fibrotic regions, inflammatory areas and neovascularization. Quantitative analysis showed that the average area with positive expression of ET-1 was 18.21±14.96%. For ETA and ETB, the mean expressed areas were respectively 15.06±13.13% and 9.20±11.09%. ET-3

did not have a significant expression. The correlation between the expression of both endothelin receptors were strongly positive ( $R=0.74$ ,  $P=0.02$ ), but the correlation between ET-1 and its receptor were negative for both ETA ( $R=-0.37$ ,  $P=0.25$ ), and ETB ( $R=-0.14$ ,  $P=0.39$ ). This data was supported by western blot analysis.

**Conclusion:** The strong correlation between ET-1 and its receptors suggests that both play a role in the pathophysiology of rheumatic mitral valve stenosis and may potentially act as biomarkers of this disease.

**Descriptors:** Rheumatic Fever. Mitral Valve Stenosis. Endothelin-1. Immunohistochemistry. Blotting, Western.

## Resumo

**Introdução:** A febre reumática representa um sério problema de saúde pública em países em desenvolvimento, com milhares de novos casos a cada ano. Ela é uma doença autoimune que ocorre em resposta à infecção por estreptococos do grupo A.

**Objetivo:** O objetivo deste estudo foi avaliar a expressão

<sup>1</sup>Universidade Federal de São Paulo (UNIFESP), São Paulo, SP, Brazil.

<sup>2</sup>Department of Clinical Biochemistry, University College London Medical School, London, UK.

<sup>3</sup>Group of Molecular Anatomy, Universidade Federal de Sergipe, São Cristóvão, SE, Brazil.

This study was carried out at Universidade Federal de Sergipe (UFS), São Cristóvão, SE, Brazil.

Financial support CNPq and Fapitec.

Correspondence address:

Sydney Correia Leão

Group of Molecular Anatomy- Universidade Federal de Sergipe Marechal Rondon Avenue b.b - Rosa Elze neighborhood - São Cristóvão, SE, Brazil

Zip code: 49100-000

E-mail: sydneyleao@hotmail.com

# Abbreviations, acronyms & symbols

BSA	Bovine serum albumin
DMEM	Dulbecco's modified Eagle's medium
ET-1	Endothelin-1
ET-3	Endothelin-3
ETA	Endothelin receptor A
ETB	Endothelin receptor B
MPS	Mucopolysaccharides
PBS	Phosphate buffered saline
RF	Rheumatic fever
RNA	Ribonucleic acid
UFS	Universidade Federal de Sergipe
VA	Valve area

proteica e imunohistoquímica para a endotelina-1 e 3 (ET-1 e ET-3) e seus receptores (ETA e ETB) em valvas mitrais reumáticas.

**Métodos:** Imunohistoquímica foi utilizada para identificar receptores de ET1/ET3 e ETA/ETB em valvas mitrais reumáticas e controles. A análise quantitativa da expressão imunohis-

toquímica para receptores de ET1/ET3 e ETA/ETB foi também efetuada. Adicionalmente, foi feita análise do *western blot* para mensurar níveis de proteínas em extratos tissulares.

**Resultados:** A expressão imunohistoquímica de ET-1 e de seu receptor predominou em valvas estenóticas, estando associada com regiões fibróticas, áreas inflamatórias e neovascularização. A análise quantitativa mostrou que a área média com expressão positiva para ET-1 foi de  $18,21 \pm 14,96\%$ . Para o ETA e o ETB, as áreas médias expressas foram, respectivamente,  $15,06 \pm 13,13\%$  e  $9,20 \pm 11,09\%$ . ET-3 não teve uma expressão significativa. A correlação entre a expressão dos dois receptores de endotelina foi fortemente positiva ( $R=0,74$ ,  $P=0,02$ ); mas a correlação entre ET-1 e o seu receptor foi negativa tanto para ETA ( $R=-0,37$ ,  $P=0,25$ ) como para ETB ( $R=-0,14$ ,  $P=0,39$ ). Estes dados foram confirmados pela análise do *western blot*.

**Conclusão:** A forte correlação entre ET-1 e seus receptores sugere que ambos têm papel importante na fisiopatologia da estenose mitral reumática, podendo potencialmente atuar como biomarcadores desta doença.

**Descritores:** Febre Reumática. Estenose da Valva Mitral. Endotelina-1. Imunoistoquímica. Western Blotting.

## INTRODUCTION

Mitral stenosis is an obstruction to blood inflow between left atrium and left ventricle caused by some structural abnormality of the mitral valve, such as annular calcification and chordal fusion<sup>[1,2]</sup>. Usually, mitral stenosis is of rheumatic origin (more than 99% of cases). Rheumatic fever (RF) is a recurring, inflammatory and autoimmune disease as a result of complications of infections by Lancefield group A  $\beta$ -hemolytic *Streptococcus pyogenes*. RF is rare in developed countries but remains a disease with high prevalence in developing countries, and is a major cause of acquired heart diseases in children and young adults, such as mitral or aortic stenosis<sup>[3-6]</sup>. It is estimated that more than 125000 people are hospitalized per year in Brazil because of acute RF<sup>[7]</sup>.

Endothelins are a family of peptides of which there are 3 isoforms: ET-1, ET-2 and ET-3, acting on 2 receptors: ETA and ETB. ET-1 is the form most produced by cardiac endothelium, being normally detected in low concentration in serum. It is related to the regulation of physiological functions including cardiovascular homeostasis<sup>[8]</sup>. However, in higher concentrations, it acts as pathogenic mediator causing vasoconstriction, fibrosis, inflammation and vascular hypertrophy<sup>[9]</sup>. ETA receptors have a greater affinity for ET-1 and are expressed in several cells in the cardiovascular system, including smooth muscle cells and fibroblasts, whereas ETB receptors are mainly expressed on endothelial cells and have the same affinity for all three endothelin isoforms. The main effects of ET-1 on ETA receptors are vasoconstriction, increased inotropism and mitogenesis; ETB receptors are asso-

ciated with endothelin-induced vasodilation via nitric oxide and prostacyclin release<sup>[10]</sup>.

Some studies show gene expression of endothelin in heart valves of patients who underwent surgical valve replacement<sup>[2,5,11,12]</sup>. The expression and synthesis of ET-1 is increased by shear and turbulent forces that are likely to occur in various forms of valvular dysfunction that impact on tissue structure and function<sup>[5]</sup>. This study aims to confirm the presence and determine endothelin and its receptor levels in rheumatic mitral valves, the importance of this peptide and how it might act as a biomarker in inflammatory processes associated with cardiovascular diseases.

## METHODS

This study focused on the quantitative analysis of immunostaining and western blotting of eleven mitral valves collected at Aracaju, SE, Brazil under local Ethics Committee approval (CAAE 2344.0.000.107.10). Additionally, we performed calcium determination on the mitral valves.

Seven mitral valve samples were obtained during heart valve surgeries in association with two major cardiovascular Surgery services located in the city of Aracaju. The control group consists of four samples from victims of fatal motorcycle accidents which were obtained at the local Institute of Legal Medicine. At autopsy, valvular changes were not evidenced; nor other signs that could be suggestive of acute or chronic rheumatic disease.

After gathering the samples, they were submerged in RNA stabilization solution made by BioAgency® and stored

in a -80°C freezer at the Morphology Department of UFS. The samples were prepared as 5 µm sections that were mounted on silanized microscope slides.

### Epidemiological profile

All the 7 patients who underwent surgical treatment between the months of June 2012 and August 2012 were male, with documented evidence of rheumatic mitral stenosis, diagnosed by echocardiographic exams associated with serological tests (ASO) and clinical history of rheumatic fever. The mean age of the patients was 33±11.56 years. There were no deaths during surgery. Echocardiographic data from the valve area (VA) and pulmonary artery systolic pressure (PASP) were obtained. The findings showed a mean valve area of 1.0±0.38 cm<sup>2</sup> and a mean PASP of 52.71±13.64 mmHg, as shown in Table 1. The mean age of the control group (four males) is 27±1.41 years old and the average mitral valve area measured at autopsy was 4.55±0.36 cm<sup>2</sup>.

### Immunohistochemistry

Standard immunohistochemistry was performed on slide-mounted tissue sections using the Avidin-Biotin Complex Alkaline Phosphatase method (ABC-Alkaline Phosphatase kit, Vector Laboratories Inc, USA) following the manufacturer's instructions as previously described<sup>[13]</sup>.

The samples were dewaxed in xylene for 10 minutes, rehydrated in decreasing concentration alcohol (100% to 50%) and immersed in distilled water. Then the slides were heated in full power microwave for 10 minutes in citrate buffer solution pH 6 and washed in phosphate buffered saline (PBS). The histological sections were circled by wax pen to contain incubation solution. Blocking normal horse serum (10 minutes) and primary antibody (30 minutes), both in PBS solution, were added. After that, slides were gently washed in PBS for 3 times. Secondary antibody in PBS solution was added for 10 minutes and then the slides were gently washed for 3 times again. Sections were incubated in Vectastain® ABC-AP reagent for 5 minutes. The sections were washed in PBS 3 times and incubated in alkaline phosphatase substrate solution 20 minutes. The slides were counterstained with

haematoxylin, tapwater was rinsed for 5 minutes, washed in distilled water 2 times, then dehydrated in increasing concentration alcohol (50% to 100%) and dewaxed in histoclear for 3 times of 5 minutes each. Vector® red substrate was used as the chromogen of this reaction.

Antibodies and their dilution: Mouse anti-human monoclonal antibody against endothelial cells (CD31, clone JC70A, 1:100, DakoCytomation, Denmark); rabbit anti-human monoclonal antibody against ET-1 and ET-3 (1:250, R & D Labs), rabbit anti-human monoclonal antibodies against ETA and ETB receptors (both 1:200, Alomone Labs, Israel) and ASO2/Thy-1 for fibroblasts (1:200, DakoCytomation, Denmark). Representative sections from each sample were also stained using haematoxylin and eosin.

### Endothelin quantification

Stained area measurement of each sample was performed using ImageJ software (National Institute of Health, Bethesda, MD, USA). The method of measurement was based on calculating the mean value derived from the red channel of a red-green-blue (RGB) digital microphotograph of the stained sections. Using a color histogram module and the statistics of the red color distribution, the specimens under examination were compared. The higher the mean intensity on a scale of 0 to 255, the more positive the specimen is. Quantification was performed obtaining the mean intensity value of each section stained by immunohistochemistry at 200x magnification, including the samples stained with ASO2/Thy-1 to identify fibroblasts. Thereafter, a ratio between the mean value in each sample for endothelins and the fibroblast was used as a constitutive control. The measurement of stained areas was repeated by a second observer.

### Western blot analysis

To examine biochemical and functional differences between control and ET-1 fibroblasts in mitral valves, we performed some western blot experiments, according previous protocols<sup>[14,15]</sup>. Fibroblasts were cultured and treated with ET-1 in floating or fixed collagen gels as described above. Alternatively, fibroblasts were grown to confluence in Dul-

Table 1. Epidemiological profile of patients and controls.

Patients	Sex	Age	VA (cm <sup>2</sup> )	PSAP	Controls	Sex	Age	VA(cm <sup>2</sup> )	PSAP
P1	M	28	0.8	33	C1	M	26	4.2	-
P2	M	32	1.8	35	C2	M	27	4.7	-
P3	M	42	0.6	54	C3	M	26	4.3	-
P4	M	24	1.1	67	C4	M	29	5.0	-
P5	M	55	0.8	55					
P6	M	24	1	60					
P7	M	26	0.9	65					
Mean		33	1	52,71429			27	4.55	-
Std. Dev		11.56	0.38	13.64			1.41	0.36	-

VA=valve area; PASP=pulmonary artery systolic pressure.

becco's modified Eagle's medium (DMEM) with 10% fetal calf serum and then serum starved in DMEM with 0.5% bovine serum albumin (BSA) for 24 h. After serum starvation, cells were stimulated with 100 nM ET-1 for 24 h with 0.5% BSA. Cell layer lysates were examined. Sodium dodecyl sulfate-polyacrylamide gel electrophoresis was performed on 12% polyacrylamide gels, and the separated proteins were transferred onto nitrocellulose membranes at 30 V for 90 min. Membranes were blocked by incubation for 1 h with 5% nonfat milk in PBS containing 0.2% Tween 20, and antigens were detected using specific antibodies. Cell layer lysates (10 µg/sample) were probed using antibodies directed against ET-1, ET-3 (R & D Labs) ETA and ETB (Alomone Labs, Israel), followed by incubation with appropriate horseradish peroxidase-conjugated bound secondary antibody (Jackson ImmunoResearch Laboratories). Signal was detected using the enhanced chemiluminescence protocol (Amersham Biosciences, Piscataway, NJ) as described by the manufacturer.

#### Calcium determination

The valve fragments were sent to the Laboratory of Analytical Chemistry, Department of Chemistry (UFS) to determine their inorganic calcium content. We also analyzed the control group. HCl was used to digest the samples, and the quantitative analysis of the inorganic calcium was performed via atomic absorption spectrometer (Varian® Atomic Absorption 240FS, Mulgrave, AUS).

#### Statistics

Statistical calculus was performed by measures of central tendency and variation. We also examined the correlation between expression of ET1 and its receptors. For correlation analysis, we used Pearson's correlation, with the significance level of 5% ( $P$  value < 0.05). The results obtained was analyzed by the software Microsoft Excel® 2007.

### RESULTS

#### Immunohistochemistry

There was dense immunostaining in stenotic mitral valves, mainly for ET-1 and ETA receptors. This staining

was particularly evident at inflammatory regions and also in close proximity to calcified areas (Figure 1). At higher magnification more discrete, localized, immunostaining was observed where ET-1 and ETA/B receptors were associated with regions of fibrosis (ASO2/Thy-1 immunostaining), inflammation and neovascularization (CD31 immunostaining) (Figure 2). In most samples there was no (or very weak) positive immunostaining for ET-3. Endothelial ET-1 staining was observed in regions of neovascularization (Figure 2).

#### Quantitative analysis

Figure 3 shows the quantitative analysis for stained area measurement data as a ratio between mean values for ET and fibroblast. The results of this quantitative analysis for rheumatic versus control samples: ET-1  $122\% \pm 13\%$  vs.  $129\% \pm 12\%$ ; ETA  $121\% \pm 7\%$  vs.  $118\% \pm 20\%$ ; ETB  $121\% \pm 12\%$  vs.  $110\% \pm 16\%$  (one control sample did not express ETB receptor). While quantitative analysis for ET showed that the average area with positive expression of ET-1 was  $18.21 \pm 14.96\%$ . For ETA and ETB, the mean expressed areas were respectively  $15.06 \pm 13.13\%$  and  $9.20 \pm 11.09\%$ . ET-3 had none or very weak expression. The correlation between the expression of both endothelin receptors were strongly positive ( $R=0.74$ ,  $P=0.02$ ), but the correlation between ET-1 and its receptor were negative for both ETrA ( $R=-0.37$ ,  $P=0.25$ ), and ETrB ( $R=-0.14$ ,  $P=0.39$ ).

Here, quantitative data is expressed at ET/ET receptor staining as a proportion of fibrotic regions. Where staining is >100% additional staining was associated with other areas such as neovascularization and inflammation; there are cases where these regions overlap (e.g. neovascularization within fibrotic regions).

#### Western blot analysis

The western blot analysis data generally supported the quantitative immunohistochemistry where ET-1 and ETA receptor protein expression were shown to be raised in RF/stenotic mitral valves compared with controls. ETB receptor protein levels were low and a small rise in stenotic valves was observed while ET-3 expression was low and there was no difference between RF patients and controls (Figure 4).

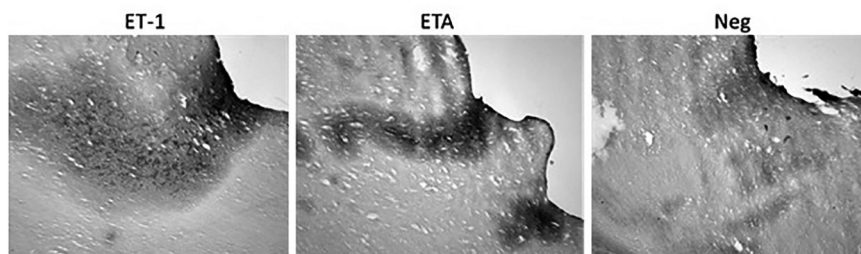

Fig. 1 - ET-1 and ETA receptor immunostaining at inflammatory and calcified regions of stenotic mitral valve. Neg=negative control



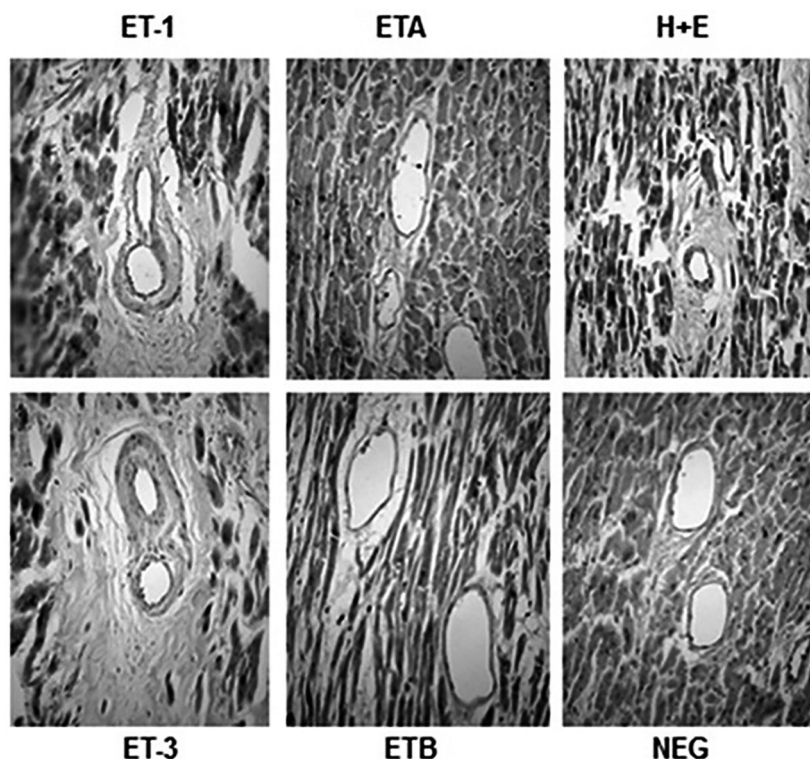

Fig. 2 - Immunostaining of sections of stenotic valve from a patient with rheumatic fever. Top left. ET-1 staining associated with fibrotic regions and neovascularization. Top middle. ETA receptor staining of fibrotic region and neovascularization. Top right. H + E-stained section. Lower left. No ET-3 immunostaining. Lower middle. ETB receptor immunostaining of fibrotic region and neovascularization. Lower right. Negative control. ET=endothelin; ETA=endothelin receptor A; ETB=endothelin receptor B

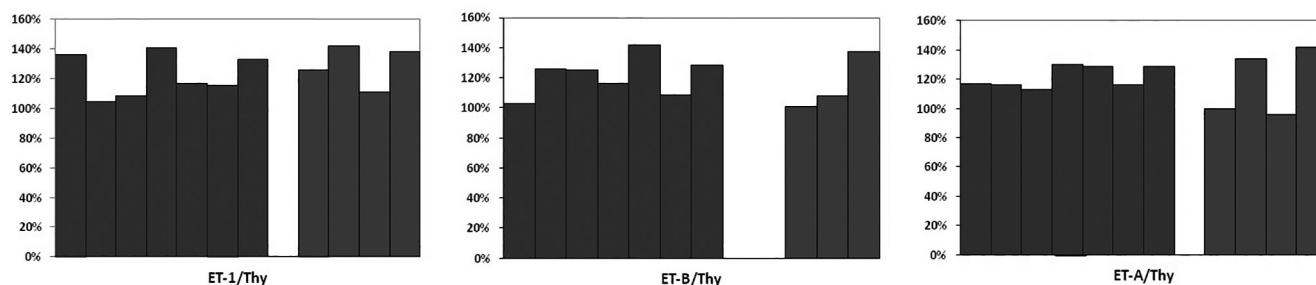

Fig. 3 - Results of quantitative analysis of ET-1 and ET receptors in mitral valves. Data presented as ET/Thy ratio (percent ET/ET receptor staining associated with fibrosis) in mitral valves from patients with RF undergoing valve replacement (n=7) and control tissue (n=4). RF=rheumatic fever; ET=endothelin

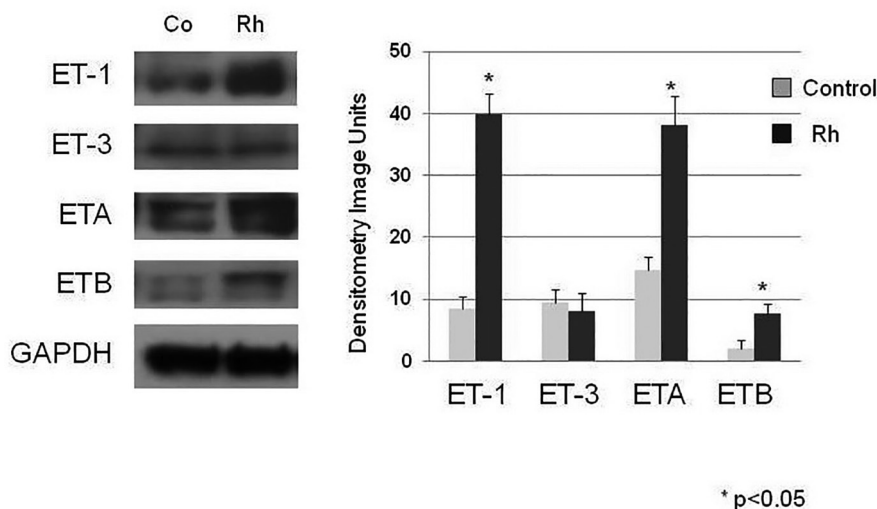

Fig. 4 - Western blot analysis of RF versus control mitral valve tissue extracts. Left. Representative blots for ET-1, ET-3, ETA and ETB receptors from control (Co) and rheumatic (Rh) mitral valve extracts. Right. Histograms of mean  $\pm$  SD of pooled data from control and rheumatic tissue.

#### Calcium determination

In fact, the group with mitral stenosis showed high levels of inorganic calcium, with an average of twenty-six times higher than the control group (Mitral Stenosis Group= $8.1 \pm 1.6$  vs. Control Group= $0.3 \pm 0.2$ ;  $P < 0.05$ ).

#### DISCUSSION

In this study we have shown that ETs and their receptors are present in mitral valves obtained from patients with RF undergoing valve replacement surgery. Early indications for a role of ET-1 in patients with mitral valve stenosis were described by Kinoshita and colleagues<sup>[16]</sup> where plasma ET-1 concentrations were higher in patients with mitral stenosis than in healthy volunteers. More recently, Chen et al.<sup>[17]</sup> measured plasma concentrations of ET-1 in patients with moderate-to-severe rheumatic mitral stenosis before and after percutaneous transluminal mitral valvuloplasty. While circulating ET-1 levels were elevated in patients with mitral stenosis the authors proposed that ET-1 release was due largely to increased systemic venous pressure and mechanical damage of the endothelium.

A protective role for ET-1 in rheumatic valvular patients with elevated pulmonary artery pressure has been proposed based on data from Huang et al.<sup>[18]</sup>. Here, patients who underwent cardiac valvular replacement were studied to determine the perioperative changes of plasma ET-1 levels and disposition of ET-1 in the pulmonary and systemic vasculature between patients with elevated pulmonary artery pressure and patients with normal pulmonary artery pressure. While ET-1

concentration did not differ between the two groups of patients, plasma ET-1 levels in the pulmonary artery and right atrium were significantly higher in patients with high pulmonary artery pressure than those with normal pulmonary artery pressure. Before cardiopulmonary bypass there was a significant pulmonary extraction of plasma ET-1 in patients with high pulmonary artery pressure but this was not seen after bypass. Since there was no transpulmonary difference of plasma ET-1 concentration in patients with normal pulmonary artery pressure either before or after bypass the authors concluded that high levels of ET-1 in the pulmonary circuit and the pulmonary extraction of the ET-1 in patients with high pulmonary artery pressure might be a protective mechanism for rheumatic valvular patients with elevated pulmonary artery pressure.

A study investigating the expression levels of ET-1 and ET(A) and ET(B) receptors in porcine mitral valves and associating transcription levels to age, leaflet location and deposition of mucopolysaccharides (MPS) has been described<sup>[19]</sup> where transcription levels of ET-1 and ET(A)-R were significantly higher in leaflets from the 'old' compared with 'young' pigs whereas gene expression of ET(B)-R was not associated with age, but increased in chordal insertion areas compared with inter-chordal areas. It was concluded that an age-related valvular degeneration occurs in porcine mitral valve leaflets and that ET-1 is involved via an action on both ET(A) and ET(B) receptors.

Regarding a potential role of ET-1 in calcification, there is evidence that this peptide is involved in vascular calcifi-

cation based on a study using both an *in vivo* model and *in vitro* calcification of vascular smooth muscle cells (VSMCs) induced by beta-glycerophosphate<sup>[20]</sup>. *In vitro*, calcium content and Ca(2+) uptake were increased in calcified VSMCs, compared with controls, but were decreased, compared with calcified VSMCs in the presence of BQ123. In addition, ET-1 content in the medium and ET-1 mRNA in VSMCs was elevated compared with normal VSMCs. These results indicated an upregulated ET-1 gene expression as well as an increased production of ET-1 in calcified aorta and VSMCs with BQ123 and bosentan significantly reducing vascular calcification suggesting that ET-1 might be involved in pathogenesis of vascular calcification. Our study revealed marked ET-1 immunostaining of microvessels in rheumatic mitral valves that was paralleled by staining of both ETAR and ETBR, an observation that may be of particular relevance to the calcification occurring in these patients<sup>[21,22]</sup>.

According other studies which found a positive correlation between ET-1 and ETA receptors with mitral stenosis in rheumatic patients, our study showed higher levels of ET-1 in rheumatic replaced valve samples in comparison to control samples. But it should be understood that the results fit to more complex valve situations to the point of not allowing the plastic; with this, we can not assert that the results can be assumed as a general rule during the natural history of mitral stenosis.

Authors' roles & responsibilities	
SCL	Final approval of the manuscript; conception and design; manuscript writing or critical review of its content
MRD	Analysis and/or interpretation of data; conception and design; operations and/or experiments conduct
MSA	Analysis and/or interpretation of data; statistical analysis
NNS	Operations and/or experiments conduct; manuscript writing or critical review of its content
ORLLT	Operations conduct and/or experiments conduct; manuscript writing or critical review of its content
WBS	Analysis and/or interpretation of data; operations and/or experiments conduct; manuscript writing or critical review of its content
TMAR	Analysis and/or interpretation of data; final approval of the manuscript; conception and design; operations and/or experiments conduct; manuscript writing or critical review of its content

## REFERENCES

1. Moura EB, Gomes MR, Corso RB, Faber CN, Carneiro FP, Pacheco YG. Amplification of the genes that codify endothelin-1 and its receptors in rheumatic mitral valves. *Arq Bras Cardiol*. 2010;95(1):122-30.
2. Carabello BA, Paulus WJ. Aortic stenosis. *Lancet*. 2009;373(9667):956-66.
3. Leão SC, Souto FM, Costa RV, Rocha T de F, Pacheco YG, Rodrigues TM. Gene expression of endothelin receptors in replaced rheumatic mitral stenotic valves. *Rev Bras Cir Cardiovasc*. 2012;27(4):512-9.
4. Leão SC, Lima MR, Nascimento HM, Octacilio-Silva S, Rodrigues TM. IL-10 and ET-1 as biomarkers of rheumatic valve disease. *Rev Bras Cir Cardiovasc*. 2014;29(1):25-30.
5. Costa LP, Domiciano DS, Pereira RMR. Características demográficas, clínicas, laboratoriais e radiológicas da febre reumática no Brasil: revisão sistemática. *Rev Bras Reumatol*. 2009;49(5):617-22.
6. Carapetis JR. Rheumatic heart disease in developing countries. *N Engl J Med*. 2007;357(5):439-41.
7. Spina GS. Doença reumática: negligenciada, mas ainda presente e morta. *Rev Med (São Paulo)*. 2008;87(2):128-41.
8. Brás-Silva C, Leite-Moreira AF. Efeitos miocárdicos da endotelina-1. *Rev Port Cardiol*. 2008;27(7-8):925-51.
9. Mayes MD. Endothelin and endothelin receptor antagonists in systemic rheumatic disease. *Arthritis Rheum*. 2003;48(5):1190-9.
10. Masaki T. Historical review: Endothelin. *Trends in Pharmacol Sci*. 2004;25(4):219-24.
11. Porto CC. Doenças do coração: prevenção e tratamento. 2ª ed. Rio de Janeiro: Guanabara Koogan; 2005.
12. Veinot JP. Pathology of inflammatory native valvular heart disease. *Cardiovasc Pathol*. 2006;15(5):243-51.
13. Haque SU, Dashwood MR, Heetun M, Shiwen X, Farooqui N, Ramesh B, et al. Efficacy of the specific endothelin receptor antagonist zibotentan (ZD4054) in colorectal cancer: a preclinical study. *Mol Cancer Ther*. 2013;12(8):1556-67.
14. Shi-Wen X, Chen Y, Denton CP, Eastwood M, Renzoni EA, Bou-Gharios G, et al. Endothelin-1 promotes myofibroblast induction through the ETA receptor via a rac/phosphoinositide 3-kinase/ Akt-dependent pathway and is essential for the enhanced contractile phenotype of fibrotic fibroblasts. *Mol Biol Cell*. 2004;15(6):2707-19.
15. Shi-Wen X, Denton CP, Dashwood MR, Holmes AM, Bou-Gharios G, Pearson JD, et al. Fibroblast matrix gene expression and connective tissue remodeling: role of endothelin-1. *J Invest Dermatol*. 2001;116(3):417-25.
16. Kinoshita O, Yoshimi H, Nagata S, Ishikura F, Kimura K, Yamabe T, et al. Rapid increase in plasma endothelin concentrations during percutaneous balloon dilatation of the mitral valve in patients with mitral stenosis. *Br Heart J*. 1993;69(4):322-6.
17. Chen MC, Wu CJ, Yip HK, Chang HW, Chen CJ, Yu TH, et al. Increased circulating endothelin-1 in rheumatic mitral stenosis:



- 
- irrelevance to left atrial and pulmonary artery pressures. *Chest*. 2004;125(2):390-6.
18. Huang CH, Huang HH, Chen TL, Wang MJ. Perioperative changes of plasma endothelin-1 concentrations in patients undergoing cardiac valve surgery. *Anaesth Intensive Care*. 1996;24(3):342-7.
19. Pedersen LG, Offenberg H, Moesgaard SG, Thomsen PD, Pedersen HD, Olsen LH. Transcription levels of endothelin-1 and endothelin receptors are associated with age and leaflet location in porcine mitral valves. *J Vet Med A Physiol Pathol Clin Med*. 2007;54(3):113-8.
20. Wu SY, Zhang BH, Pan CS, Jiang HF, Pang YZ, Tang CS, et al. Endothelin-1 is a potent regulator in vivo in vascular calcification and in vitro in calcification of vascular smooth muscle cells. *Peptides*. 2003;24(8):1149-56.
21. Rajamannan NM, Nealis TB, Subramaniam M, Pandya S, Stock SR, Ignatiev CI, et al. Calcified rheumatic valve neoangiogenesis is associated with vascular endothelial growth factor expression and osteoblast-like bone formation. *Circulation*. 2005;111(24):3296-301.
22. Mariscalco G, Lorusso R, Sessa F, Bruno VD, Piffaretti G, Banach M, et al. Imbalance between pro-angiogenic and anti-angiogenic factors in rheumatic and mixomatous mitral valves. *Int J Cardiol*. 2011;152(3):337-44.