



Revista Paulista de Pediatria

ISSN: 0103-0582

rpp@spsp.org.br

Sociedade de Pediatria de São Paulo  
Brasil

M. Rosa, Rafael Fabiano; M. Rosa, Rosana Cardoso; Boff Lorenzen, Marina; G. Zen,  
Paulo Ricardo; Graziadio, Carla; Adriano Paskulin, Giorgio  
Craniofacial abnormalities among patients with Edwards Syndrome  
Revista Paulista de Pediatria, vol. 31, núm. 3, septiembre-, 2013, pp. 293-298  
Sociedade de Pediatria de São Paulo  
São Paulo, Brasil

Available in: <http://www.redalyc.org/articulo.oa?id=406038969004>

- How to cite
- Complete issue
- More information about this article
- Journal's homepage in redalyc.org

redalyc.org

Scientific Information System

Network of Scientific Journals from Latin America, the Caribbean, Spain and Portugal

Non-profit academic project, developed under the open access initiative

# Craniofacial abnormalities among patients with Edwards Syndrome

*Anormalidades craniofaciais em pacientes com Síndrome de Edwards*

*Anormalidades craniofaciales entre pacientes con síndrome de Edwards*

Rafael Fabiano M. Rosa<sup>1</sup>, Rosana Cardoso M. Rosa<sup>2</sup>, Marina Boff Lorenzen<sup>3</sup>, Paulo Ricardo G. Zen<sup>4</sup>, Carla Graziadio<sup>5</sup>, Giorgio Adriano Paskulin<sup>6</sup>

## ABSTRACT

**Objective:** To determine the frequency and types of craniofacial abnormalities observed in patients with trisomy 18 or Edwards syndrome (ES).

**Methods:** This descriptive and retrospective study of a case series included all patients diagnosed with ES in a Clinical Genetics Service of a reference hospital in Southern Brazil from 1975 to 2008. The results of the karyotypic analysis, along with clinical data, were collected from medical records.

**Results:** The sample consisted of 50 patients, of which 66% were female. The median age at first evaluation was 14 days. Regarding the karyotypes, full trisomy of chromosome 18 was the main alteration (90%). Mosaicism was observed in 10%. The main craniofacial abnormalities were: microretrognathia (76%), abnormalities of the ear helix/dysplastic ears (70%), prominent occiput (52%), posteriorly rotated (46%) and low set ears (44%), and short palpebral fissures/blepharophimosis (46%). Other uncommon — but relevant — abnormalities included: microtia (18%), orofacial clefts (12%), preauricular tags (10%), facial palsy (4%), encephalocele (4%), absence of external auditory canal (2%) and asymmetric face (2%). One patient had an initial suspicion of oculo-auriculo-vertebral spectrum (OAVS) or Goldenhar syndrome.

**Conclusions:** Despite the literature description of a characteristic clinical presentation for ES, craniofacial alterations may be variable among these patients. The OAVS findings in this sample are noteworthy. The association of ES with OAVS has been reported once in the literature.

**Key-words:** chromosomes, human, pair 18; trisomy; chromosome aberrations; craniofacial abnormalities; Goldenhar syndrome.

## RESUMO

**Objetivo:** Verificar a frequência e os tipos de alterações craniofaciais observadas em pacientes com trissomia do cromossomo 18 ou síndrome de Edwards (SE).

**Métodos:** Estudo descritivo e retrospectivo de uma série de casos que incluiu todos os pacientes diagnosticados com SE em um Serviço de Genética Clínica de um hospital de referência do sul do país, no período de 1975 a 2008. Os resultados da análise cariotípica, juntamente com dados clínicos, foram coletados a partir dos prontuários médicos.

**Resultados:** A amostra foi composta de 50 pacientes. Destes, 66% eram do sexo feminino. A mediana da idade no momento da primeira avaliação foi de 14 dias. Quanto aos cariótipos, a trissomia livre do cromossomo 18 foi a al-

Instituição: Universidade Federal de Ciências da Saúde de Porto Alegre (UFCSPA) e Complexo Hospitalar Santa Casa de Porto Alegre (CHSCPA)  
<sup>1</sup>Doutor pelo Programa de Pós-Graduação em Patologia da UFCSPA; Geneticista Clínico do Hospital Materno Infantil Presidente Vargas, Porto Alegre, RS, Brasil

<sup>2</sup>Aluna de Mestrado do Programa de Pós-Graduação em Patologia da UFCSPA, Porto Alegre, RS, Brasil

<sup>3</sup>Acadêmica do Curso de Medicina da UFCSPA, Porto Alegre, RS, Brasil

<sup>4</sup>Doutor pelo Programa de Pós-Graduação em Patologia da UFCSPA; Professor-Adjunto da Disciplina de Genética Clínica da UFCSPA, Porto Alegre, RS, Brasil

<sup>5</sup>Aluna de Doutorado do Programa de Pós-Graduação em Patologia da UFCSPA; Professora-Assistente da Disciplina de Genética Clínica da UFCSPA, Porto Alegre, RS, Brasil

<sup>6</sup>Doutor pelo Programa de Pós-Graduação em Genética e Biologia Molecular da Universidade Federal do Rio Grande do Sul (UFRGS); Professor-Associado da Disciplina de Genética Clínica da UFCSPA, Porto Alegre, RS, Brasil

Endereço para correspondência:

Paulo Ricardo G. Zen  
 Rua Sarmento Leite, 245, sala 403 – Centro  
 CEP 90050-170 – Porto Alegre/RS  
 E-mail: paulozen@ufcspa.edu.br

Fonte financiadora: Coordenação de Aperfeiçoamento de Pessoal de Nível Superior (Capes)

Conflito de interesse: nada a declarar

Recebido em: 5/2/2013

Aprovado em: 25/3/2013

teração principal (90%). Observou-se mosaicismo em 10%. As principais anormalidades craniofaciais observadas consistiram de microrretrognatia (76%), anormalidades de hélix das orelhas/orelhas displásicas (70%), occipital proeminente (52%), orelhas retrovertidas (46%) e baixo implantadas (44%) e fendas palpebrais pequenas/blefarofimose (46%). Outras anormalidades incomuns, mas relevantes, foram microtia (18%), fendas orofaciais (12%), apêndices pré-auriculares (10%), paralisia facial (4%), encefalocele (4%), ausência de conduto auditivo externo (2%) e assimetria de face (2%). Um dos pacientes apresentava suspeita inicial de espectro óculo-aurículo-vertebral (EOAV) ou síndrome de Goldenhar.

**Conclusões:** Apesar da descrição na literatura de quadro clínico usualmente característico para a SE, as alterações craniofaciais podem ser variáveis nesses pacientes. Chamam atenção os achados pertencentes ao EOAV, sendo que a associação de SE com essa condição foi observada na literatura em um relato de caso.

**Palavras-chave:** cromossomos humanos par 18; trissomia; aberrações cromossômicas; anormalidades craniofaciais; síndrome de Goldenhar.

## RESUMEN

**Objetivo:** Verificar la frecuencia y los tipos de alteraciones craniofaciales observadas en pacientes con trisomía del cromosoma 18 o síndrome de Edwards (SE).

**Métodos:** Estudio descriptivo y retrospectivo de una serie de casos que incluyó a todos los pacientes diagnosticados con SE en un Servicio de Genética Clínica de un hospital de referencia en el sur de Brasil, en el periodo de 1975 a 2008. Los resultados del análisis cariotípico, juntamente con datos clínicos, fueron recogidos a partir de los prontuarios médicos.

**Resultados:** La muestra fue compuesta por 50 pacientes. De estos, el 66% eran del sexo femenino. La mediana de edad en el momento de la primera evaluación fue de 14 días. Respecto a los cariotipos, la trisomía libre del cromosoma 18 fue la alteración principal (90%). Se observó mosaicismo en el 10%. Las principales anormalidades craniofaciales observadas consistieron en microrretrognatia (76%), anormalidades de hélix de las orejas/orejas displásicas (70%), occipital prominente (52%), orejas retrovertidas (46%) y bajo implantadas (44%) y hendiduras palpebrales/blefarofimosis (46%). Otras anormalidades poco comunes, pero relevantes, fueron microtia (18%), hendiduras orofaciales (12%), apêndices preauriculares (10%), parálisis facial (4%), encefalocele (4%), ausencia de conduto auditivo externo (2%) y asimetría facial (2%).

Uno de los pacientes presentaba sospecha inicial de espectro óculo-auricular-vertebral (EOAV) o síndrome de Goldenhar.

**Conclusiones:** A pesar de la descripción en la literatura de cuadro clínico usualmente característico para la SE, las alteraciones craniofaciales pueden ser variables en esos pacientes. Llamam la atención los hallazgos pertenecientes al EOAV, siendo que la asociación de SE con esa condición se observó en la literatura en un relato de caso.

**Palabras clave:** cromosomas humanos par 18; trisomía; aberraciones cromosómicas; anormalidades craniofaciales; síndrome de Goldenhar.

## Introduction

Edwards' syndrome, also known as Trisomy 18, was first described in 1960 by Edwards *et al*<sup>(1)</sup>. It is considered the second most frequently observed autosomal trisomy at birth (second only to Trisomy 21 – Down syndrome). Its prevalence is estimated at about 1 to 3,600–8,500 live births, and is predominant in female individuals<sup>(2-9)</sup>. The syndrome is characterized by a limited survival. Most fetuses with Edwards' syndrome will die during fetal life, and among those who live, the median survival is usually varied from 2.5 to 14.5 days<sup>(2-8)</sup>.

The syndrome has a quite broad spectrum of clinical manifestations, and there is a description of more than 130 different anomalies in the literature to date, which may involve virtually all organs and systems. However, none of them is pathognomonic, what may hinder the recognition of the syndrome, especially in patients without main classic findings<sup>(10,11)</sup>.

Thus, the objective of this study was to determine the frequency of occurrence and the types of craniofacial alterations in a sample of patients with Edwards' syndrome evaluated in a period of over 30 years.

## Method

A retrospective and descriptive study of all patients diagnosed with Edwards' syndrome in the Clinical Genetics Service at Universidade Federal de Ciências da Saúde de Porto Alegre (UFCSPA)/Complexo Hospitalar Santa Casa de Porto Alegre (CHSCPA), a reference hospital in southern Brazil, in the period from 1975 to 2008. The patients described were also part of the work of Rosa *et al*<sup>(12)</sup> and Rosa *et al*<sup>(13)</sup>, who described in detail their findings on limb abnormalities and cardiac evaluation, respectively. All patients underwent examination by GTG banding karyotype from peripheral blood sample in the same

laboratory (Cytogenetics Laboratory of Universidade Federal de Ciências da Saúde de Porto Alegre - UFCSPA). The results, along with clinical data, were collected from the medical records. This study was approved by the Research Ethics Committee of the Hospital. The results were analyzed by two-tailed Fisher's exact test, using the PEPI (Programs for Epidemiologists) (version 4.0). Significance was established at  $p < 0.05$ .

## Results

The sample was composed of 50 patients diagnosed with Edwards' syndrome. Among these, 66% were female. The age at first assessment ranged from 1 day to 16 years (median: 14 days). Regarding the results of karyotypes, the trisomy of chromosome 18 was the main abnormality, identified in 90% of cases. The presence of chromosomal mosaicism (usually, lineage with full trisomy of chromosome 18 associated with a normal one) was verified in 10% of patients. The mean of metaphase plaques analyzed was 25.

The main craniofacial abnormalities observed were microretrognathia (76%), abnormal ear helix/dysplastic ears (70%), prominent occipital (52%), Retroverted ears (46%) and low-set ears (44%), and blepharophimosis/short palpebral fissures (46%) (Figure 1). Another relevant abnormality, though less

frequent, included orofacial clefts (12%), ranging from cleft lip to bilateral cleft lip and palate. The unusual findings consisted of microtia (18%) (mostly bilateral – the unilateral cases were all on the right side), preauricular appendages (10%) (mostly unilateral and on the left side), facial paralysis (4%), encephalocele (4%) and absence of external auditory canal (2%). The encephalocele involved occipital region in both cases (Table 1). Suspected Edwards' syndrome was observed in 34% of patients. One of them presented initial suspicion of oculo-auriculo-vertebral spectrum (OAVS), or Goldenhar syndrome, and had bilateral iris abnormality, micrognathia, preauricular left appendages, bilateral microtia and absence of the left external auditory canal. His chromosomal constitution was 47,XY,+18 (mosaicism not detected).

It was also evaluated whether the presence of mosaicism could be related to the clinical manifestations presented by patients. Thus, the frequencies of the major clinical findings observed in the sample (with levels above 40%) were compared between the group of patients with and without mosaicism. Among these, only the lack of association of short palpebral fissures/ blepharophimosis with mosaicism was close to significance ( $p = 0.054$  – there was no presence of mosaicism in any of the patients with this finding). Among the total, only two patients (4%) had simultaneous description of all of the most

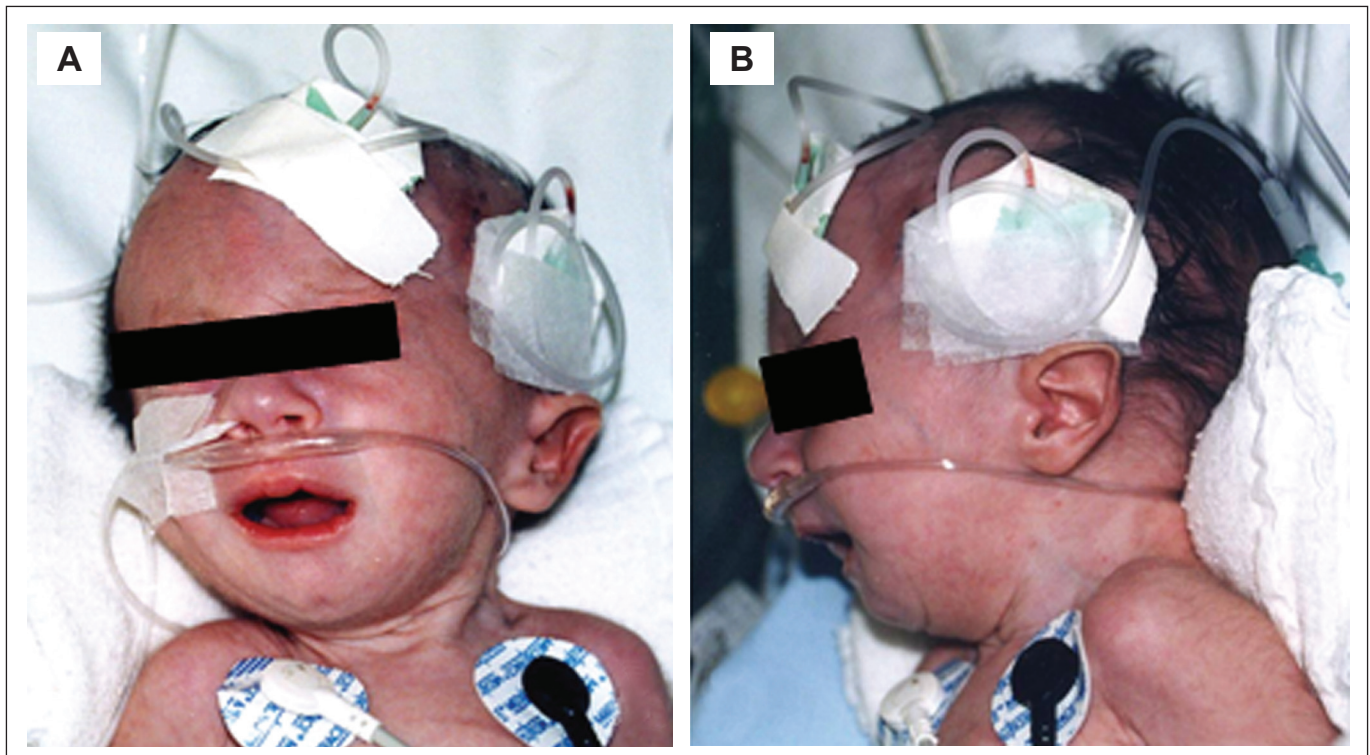

**Figure 1** - Craniofacial findings of a patient with Edwards' syndrome in the study sample. Note particularly micrognathia (B) and low-set ear faun (A and B)

**Table 1** - Frequency of craniofacial abnormalities observed in patients in the sample compared to those described in the literature

Studies	Score	Marion et al <sup>(15)</sup>	Present study	Taylor <sup>(16)</sup>	Le Marec et al <sup>(17)</sup>	Hodes et al <sup>(18)</sup>	Kinoshita et al <sup>(19)</sup>	Sugayama et al <sup>(20)</sup>	Lin et al <sup>(21)</sup>	Hsiao et al <sup>(22)</sup>
Sample (n)			50	27	20	29	31	24	39	31
Findings			(%)	(%)	(%)	(%)	(%)	(%)	(%)	(%)
Skull										
Prominent occiput	5	52	—	—	—	69	>50	88	72	55
Bitemporal narrowing	5	10	—	—	—	—	—	—	≤8	—
Microcephaly	3	8	8	—	—	72	—	100	56	52
Encephalocele	—	4	—	—	—	—	—	4	—	—
Face										
Facial paralysis	—	4	—	—	—	—	—	—	≤8	—
Asymmetrical face	—	2	—	—	—	—	—	—	—	—
Triangular	—	6	—	—	—	—	—	—	18	—
Eyes										
Short palpebral fissures/blepharophimosis	5	46	—	—	—	28	<50	80	21	22
Epicanthus	3	16	41	—	—	14	—	17	≤8	—
Upward slanting palpebral fissures	1	10	—	—	—	14	—	—	—	—
Downward slanting palpebral fissures	1	8	—	—	—	10	—	—	—	—
Microphthalmia	—	6	27	—	—	31	—	—	≤8	—
Iris abnormality	1	4	—	—	—	—	—	—	—	—
Hypoplastic supraorbital ridges	3	4	—	—	—	—	—	75	—	—
Ptosis	—	2	—	—	—	—	—	—	—	—
Corneal clouding	3	6	—	—	—	3	—	—	13	16
Hypertelorism	—	2	81	—	—	—	—	—	33	—
Nose										
Hypoplastic nasal root	—	6	—	—	—	—	—	—	—	—
Prominent nasal bridge	—	—	—	—	—	—	—	—	10	—
Choanal atresia	1	—	—	—	—	—	—	—	10	13
Mouth										
Microretrognathia	5	76	92	95	86	86	>50	100	64	58
High/ogival palate	5	22	—	70	48	48	<50	92	38	—
Microstomia	—	14	—	70	21	21	<50	83	—	61
Cleft lip and/or palate	1	12	15	15	3	3	<50	—	≤8	—
Limitation of mouth opening	5	—	—	—	—	—	—	—	—	—
Ears										
Abnormalities of the ear helix/dysplastic ears	5	70	88	100	100	100	>50	100	90	71
Retroverted ears	—	46	—	—	—	—	—	—	—	—
Low-set ears	5	44	92	95	—	—	>50	—	90	71
Microtia	—	18	—	—	—	—	—	—	—	—
Preauricular appendages	—	10	—	—	—	—	—	—	—	—
Absence of external auditory canal	—	2	—	—	—	—	<50	—	—	—
Neck										
Short neck	—	26	62	—	—	14	<50	—	—	—
Redundant skin at the nape	—	16	31	—	—	21	<50	—	21	—



frequent findings. No patient with abnormal iris (especially coloboma), cleft lip and/or palate, and microtia presented mosaicism. On the other hand, the latter was observed in the only case with facial asymmetry of the study. The patient presented a chromosomal constitution with a predominance of normal lineage (47,XY,+18[5]/46,XY[35]).

## Discussion

In this sample, the main chromosomal constitution observed was the full trisomy of chromosome 18, which was consistent with the literature, which describes a frequency around 95%. Mosaicism is considered a rare finding and was observed in 10% of patients in this study. This also applies to translocations. However, even with no cases of this chromosomal abnormality in the sample, its importance should be highlighted, especially with regard to genetic counseling, once the karyotype assessment of parents is indicated in cases of translocation, in order to verify whether one of them has the same chromosomal abnormality<sup>(14)</sup>.

Despite reports in the literature of a clinical condition usually characteristic of Edwards' syndrome, craniofacial alterations may show variable in these patients. In this sample, only 4% of subjects had simultaneously all the main findings. Analyzing the studies described in the literature, a wide variation in the frequency of some of these abnormalities can also be observed (Table 1)<sup>(15-22)</sup>. The main changes observed both in this work and in the literature were microretrognathia and dysplastic ears/ear helix abnormalities. Those are described in usually 80% of patients. In several studies, this finding of ear abnormality is reported in all subjects<sup>(17,18,20)</sup>. These alterations present maximum punctuation in the scoring system of Marion *et al*<sup>(15)</sup>, a tool developed especially for neonatologists in order to try to optimize the recognition of individuals with Edwards' syndrome (Table 1)<sup>(15-22)</sup>. Other findings commonly observed in this study and in the literature consisted of prominent occiput, small palpebral fissures/blepharophimosis, low-set ears, short neck (often with excess skin or webbed) and high/ogival palate. The finding of posteriorly rotated ears was common in this evaluation, being verified in 46% of patients. However, there was no description of the frequency of this alteration in other studies (Table 1)<sup>(15-22)</sup>.

The frequency of hypoplastic supraorbital ridges appears to have been underestimated in the sample, probably due to a measurement bias. In the literature review, only one study describes its frequency. Sugayama *et al*<sup>(20)</sup> reported it in 75% of cases. This may also apply to findings of hypertelorism and limitation of mouth opening, an abnormality that is more functional rather

than structural. The frequency of microcephaly verified in the present study was also noteworthy. While many studies reported values above 50%<sup>(18,20-22)</sup>, the frequency observed here, such as in the study by Taylor<sup>(16)</sup>, was of 8%, which may be related to the definition of microcephaly used. It was considered microcephaly not only when the measure of the head circumference was lower than the second percentile for the age of the patient, but also below that percentile for size/length (i.e., both absolute as relative microcephaly). There is no description of the way this variable was assessed in the other studies. Cleft lip and/or palate is described usually in less than 15% of patients, which was in line with the ratio found here. Encephalocele, in turn, is considered an uncommon finding. There was a description of only one patient with this finding in the review by Moore *et al*<sup>(23)</sup> and other case in the series of Sugayama *et al*<sup>(20)</sup>. In both reports, such as in this sample, encephalocele presented involvement of the occipital region.

In clinical practice, there is the idea that individuals with mosaicism tend to have a milder clinical presentation. In the literature there are no comparisons between the anomalies identified in individuals with or without mosaicism. Anyhow, in the analysis performed in this study, there were no differences between these two subgroups of patients. Only for the presence of short palpebral fissures/blepharophimosis, there were values close to significance, suggesting that this finding may be less frequent in individuals with mosaicism. However, one of the limitations of this analysis was the low number of patients with this chromosomal constitution (n=5). Perhaps studies with a larger number of individuals may prove the existence of differences between the subgroups.

The presence of findings related to OAVS, such as facial asymmetry, microtia, and pre-auricular appendages, was noteworthy<sup>(24-26)</sup>, and their association with Edwards' syndrome was already reported in the literature<sup>(27)</sup>. Therefore, the OAVS could be considered a potential differential diagnosis for Edwards' syndrome. It is an etiologically heterogeneous condition and highly variable phenotypically, characterized by the involvement of the structures originating in the first branchial arches, in particular. The findings related to OAVS include anomalies, normally asymmetric, of ears, face, eyes, and spine; and there are different types of criteria for the diagnosis described in the literature. Strömland *et al*, for instance, considered necessary for the diagnosis of OAVS the presence of normal chromosomal constitution and phenotypic abnormalities involving at least two of the following areas: oro-craniofacial, ocular, auricular, and vertebral<sup>(28)</sup>. There are also descriptions in the literature of branchial abnormalities

affecting individuals with Edwards' syndrome; however, these are rare. Verloes *et al* described three patients, two with extreme microtia and absence of the external auditory canal, and one with hemifacial microsomia<sup>(29)</sup>. Inner ear abnormalities, such as absence of cochlear nerve fibers and utriculoendolymphatic valve, were described by Wright *et al*<sup>(30)</sup>. Interestingly, although there were no reports of patients with Edwards' syndrome with pre-auricular appendages, the sample presented 5 patients (10%) with this finding. Facial asymmetry, a common alteration in the OAVS, has been associated to the presence of mosaicism in the literature<sup>(31)</sup>, as observed in the only individual of the sample with this finding.

Therefore, craniofacial abnormalities are common in individuals with Edwards' syndrome. However, classic findings, such as dysplastic ears, micrognathia, and prominent occiput may not be present, hampering the syndrome's recognition.

Therefore, health professionals who might come across such syndrome, especially pediatricians and neonatologists, should be aware of this variability, besides the possibility of unusual clinical findings such as microtia, preauricular appendages, encephalocele, and absence of external auditory canal. Hence the importance of evaluation by karyotype testing, in order to identify these patients and, consequently, conduct the appropriate monitoring of these individuals and their families, including genetic counseling.

## Acknowledgements

To the Scientific Initiation Program of Universidade Federal de Ciências da Saúde de Porto Alegre (PIC-UFCSPA) and to Capes (Coordination for the Improvement of Higher Education Personnel) for the scholarships received.

## References

1. Edwards JH, Harnden DG, Cameron AH, Crosse VM, Wolff OH. A new trisomic syndrome. *Lancet* 1960;1:787-90.
2. Rosa RF, Rosa RC, Lorenzen MB, de Moraes FN, Graziadio C, Zen PR *et al*. Trisomy 18: experience of a reference hospital from the south of Brazil. *Am J Med Genet A* 2011;155A:1529-35.
3. Carter PE, Pearn JH, Bell J, Martin N, Anderson NG. Survival in trisomy 18. Life tables for use in genetic counselling and clinical paediatrics. *Clin Genet* 1985;27:59-61.
4. Young ID, Cook JP, Mehta L. Changing demography of trisomy 18. *Arch Dis Child* 1986;61:1035-6.
5. Goldstein H, Nielsen KG. Rates and survival of individuals with trisomy 13 and 18. Data from a 10-year period in Denmark. *Clin Genet* 1988;34:366-72.
6. Root S, Carey JC. Survival in trisomy 18. *Am J Med Genet* 1994;49:170-4.
7. Embleton ND, Wyllie JP, Wright MJ, Burn J, Hunter S. Natural history of trisomy 18. *Arch Dis Child Fetal Neonatal Ed* 1996;75:F38-41.
8. Rasmussen SA, Wong LY, Yang Q, May KM, Friedman JM. Population-based analyses of mortality in trisomy 13 and trisomy 18. *Pediatrics* 2003;111:777-84.
9. Weber WW. Survival and the sex ratio in trisomy 17-18. *Am J Hum Genet* 1967;19:369-77.
10. Jones KL. Smith's recognizable patterns of human malformation. 6<sup>th</sup> ed. Philadelphia: Elsevier Saunders; 2006.
11. Zen PR, Rosa RF, Rosa RC, Dale Mulle L, Graziadio C, Paskulin GA. Unusual clinical presentations of patients with Patau and Edwards syndromes: a diagnostic challenge? *Rev Paul Pediatr* 2008;26:295-9.
12. Rosa RF, Rosa RC, Lorenzen MB, Zen PR, de Oliveira CA, Graziadio C *et al*. Limb abnormalities on trisomy 18: evidence for early diagnosis. *J Pediatr (Rio J)* 2012;88:401-5.
13. Rosa RF, Rosa RC, Lorenzen MB, de Oliveira CA, Graziadio C, Zen PR *et al*. Trisomy 18: frequency, types, and prognosis of congenital heart defects in a Brazilian cohort. *Am J Med Genet A* 2012;158A:2358-61.
14. Chen H. Atlas of genetic diagnosis and counseling. Humana Press: New Jersey; 2006.
15. Marion RW, Chitayat D, Hutcheon RG, Neidich JA, Zackai EH, Singer LP *et al*. Trisomy 18 score: a rapid, reliable diagnostic test for trisomy 18. *J Pediatr* 1988;113:45-8.
16. Taylor AI. Autosomal trisomy syndromes: a detailed study of 27 cases of Edwards' syndrome and 27 cases of Patau's syndrome. *J Med Genet* 1968;5:227-52.
17. Le Marec BM, Lair JC, Kérisit J, Le Mée F, Sénécal J. 20 cases of trisomy 18. Sex-ratio in relation to age of the mother. *Ann Pediatr (Paris)* 1977;24:125-36.
18. Hodes ME, Cole J, Palmer CG, Reed T. Clinical experience with trisomies 18 and 13. *J Med Genet* 1978;15:48-60.
19. Kinoshita M, Nakamura Y, Nakano R, Morimatsu M, Fukuda S, Nishimi Y *et al*. Thirty-one autopsy cases of trisomy 18: clinical features and pathological findings. *Pediatr Pathol* 1989;9:445-57.
20. Sugayama SM, Kim CA, Utagawa CY, Albano LM, Bertola DR, Koifmann CP *et al*. Estudo genético-clínico de 24 pacientes com trissomia 18 (síndrome de Edwards). *Pediatrics (São Paulo)* 1999;21:133-43.
21. Lin HY, Lin SP, Chen YJ, Hung HY, Kao HA, Hsu CH *et al*. Clinical characteristics and survival of trisomy 18 in a medical center in Taipei, 1988-2004. *Am J Med Genet A* 2006;140A:945-51.
22. Hsiao CC, Tsao LY, Chen HN, Chiu HY, Chang WC. Changing clinical presentations and survival pattern in trisomy 18. *Pediatr Neonatol* 2009;50:147-51.
23. Moore CA, Harmon JP, Padilla LM, Castro VB, Weaver DD. Neural tube defects and omphalocele in trisomy 18. *Clin Genet* 1988;34:98-103.
24. Rosa RF, Dall'agnol L, Zen PR, Pereira VL, Graziadio C, Paskulin GA. Oculo-auriculo-vertebral spectrum and cardiac malformations. *Rev Assoc Med Bras* 2010;56:62-6.
25. Rosa RF, Zen PR, Flores JA, Golendziner E, Pilla CB, Roman T *et al*. Oculo-auriculo-vertebral spectrum in patients with congenital heart defects. *Arq Bras Cardiol* 2010;95:436-9.
26. Rosa RF, Silva AP, Goetze TB, Bier Bde A, Almeida ST, Paskulin GA *et al*. Ear abnormalities in patients with oculo-auriculo-vertebral spectrum (Goldenhar syndrome). *Braz J Otorhinolaryngol* 2011;77:455-60.
27. Greenberg F, Herman G, Stal S, Gruber H, Ledbetter DH. Chromosome abnormalities associated with facio-auriculo-vertebral spectrum. *Am J Med Genet* 1988;31:170.
28. Strömland K, Miller M, Sjögreen L, Johansson M, Joelsson BM, Billstedt E *et al*. Oculo-auriculo-vertebral spectrum: associated anomalies, functional deficits and possible developmental risk factors. *Am J Med Genet A* 2007;143A:1317-25.
29. Verloes A, Seret N, Bernier V, Gonzales M, Herens C, Koulischer L. Branchial arch anomalies in trisomy 18. *Ann Genet* 1991;34:22-4.
30. Wright CG, Brown OE, Meyerhoff WL, Rutledge JC. Inner ear anomalies in two cases of trisomy 18. *Am J Otolaryngol* 1985;6:392-404.
31. Zen PR, Rosa RF, Rosa RC, Graziadio C, Paskulin GA. New report of two patients with mosaic trisomy 9 presenting unusual features and longer survival. *Sao Paulo Med J* 2011;129:428-32.