



Autopsy and Case Reports

E-ISSN: 2236-1960

autopsy.hu@gmail.com

Hospital Universitário da Universidade de  
São Paulo  
Brasil

Baylon, Simone Cristina; Vieira de Barros, Marcos dos Santos; Guilherme Christiano,  
Celso; Lovisolo, Silvana Maria; Mulele Pinto Santa Rosa, Vladimir  
Rectal tuberculosis in an HIV-infected patient: case report  
Autopsy and Case Reports, vol. 4, núm. 3, julio-septiembre, 2014, pp. 65-69  
Hospital Universitário da Universidade de São Paulo  
São Paulo, Brasil

Available in: <http://www.redalyc.org/articulo.oa?id=576060826011>

- How to cite
- Complete issue
- More information about this article
- Journal's homepage in redalyc.org

redalyc.org

Scientific Information System

Network of Scientific Journals from Latin America, the Caribbean, Spain and Portugal

Non-profit academic project, developed under the open access initiative

## Rectal tuberculosis in an HIV-infected patient: case report

Simone Cristina Baylon<sup>a</sup>, Marcos dos Santos Vieira de Barros<sup>b</sup>, Celso Guilherme Christiano<sup>a</sup>, Silvana Maria Lovisololo<sup>c</sup>, Vladimir Mulele Pinto Santa Rosa<sup>d</sup>

Baylon SC, Barros MSV, Christiano CG, Lovisololo SM, Rosa VMPS. Rectal tuberculosis in an HIV-infected patient: case report. *Autopsy Case Rep* [Internet]. 2014;4(3):65-9. <http://dx.doi.org/10.4322/acr.2014.031>

### ABSTRACT

The gastrointestinal (GI) tract has been increasingly affected by tuberculosis, especially in immunocompromised patients. Although strict rectal involvement is rare, the GI site mostly affected is the ileocecal region. Thus, tuberculosis should always be considered in the differential diagnosis of perianal and rectal lesions, and more so in patients infected by the HIV virus. The authors report the case of a 32-year-old man presenting a long-term history of fever, night sweats, weight loss, bloody diarrhea, fecal incontinence, tenesmus, and rectal pain. HIV serology was positive. The patient underwent anoscopy and biopsy, which disclosed the diagnosis of rectal tuberculosis. Thus the patient was referred to an outpatient clinic to follow the standard treatment.

### Keywords

Tuberculosis; Proctitis; Diarrhea; Acquired Immunodeficiency Syndrome.

### INTRODUCTION

Worldwide, tuberculosis remains the major cause of morbidity and mortality, by infectious disease, affecting approximately 30-50% of the world's population (3 billion people), which corresponds roughly to 8–10 million people a year, more than 3 million in Sub-Saharan Africa, and 5,000 deaths per day (2.3 million per year). The HIV pandemics, lack of adherence to national tuberculosis control programs, and worsening of economic situations, are among various contributing factors for the high incidence of tuberculosis.<sup>1</sup>

In 2013, 71,123 new cases of tuberculosis were diagnosed in Brazil, corresponding to the incidence

rate of 35.4/100,000 inhabitants. Among them, 85.7% presented pulmonary involvement and 65.2% of them were bacilliferous.<sup>2</sup>

The resurgence of tuberculosis, with the HIV pandemics, brought a new spectrum of clinical presentation,<sup>3</sup> with increased incidence of extrapulmonary manifestations reaching up to 50%.<sup>4</sup> AIDS patients are particularly susceptible to extrapulmonary tuberculosis, with the incidence occurring up to 76% in some series. In this setting, the lymphatic, urinary, digestive, and central nervous system are mostly affected,<sup>5-8</sup> while the terminal ileum

<sup>a</sup> Endoscopy Service – Hospital Universitário – Universidade de São Paulo, São Paulo/SP – Brazil.

<sup>b</sup> Department of Surgery – Hospital Universitário – Universidade de São Paulo, São Paulo/SP – Brazil.

<sup>c</sup> Anatomic Pathology Service – Hospital Universitário – Universidade de São Paulo, São Paulo/SP – Brazil.

<sup>d</sup> Department of Surgery – Faculdade de Medicina – Universidade de São Paulo, São Paulo/SP – Brazil.



and the cecum are predominantly involved in the gastrointestinal (GI) tract.<sup>3</sup>

Due to the increasing number of new cases of tuberculosis, and the varied forms of GI presentation,<sup>9</sup> tuberculosis should always be considered in the differential diagnosis of perianal and rectal lesions, like fistulas and abscesses, which are unresponsive to conventional treatment. This will avoid delay in diagnosis and treatment.

## CASE REPORT

A 32-year-old Caucasian man sought medical care, complaining of a 2-month history of rectal pain, tenesmus, bloody diarrhea with mucus, anal incontinence, nocturnal sweating, fever, weight loss (15% of his regular weight) and non-specific back pain. He had been diagnosed with an anal fissure and was referred to a proctologist. His past medical history was unremarkable; he denied tabagism, alcoholic consumption, or illicit drug abuse. At hospital admission, examination revealed an ill-looking and emaciated patient. Respiratory and cardiovascular examinations were normal; however, the abdomen was diffusely tender, mainly in the hypogastric region, without signs of peritonism or viscera enlargement. No lymphadenopathy was found.

Laboratory examination was normal except for a microcytic and normochromic anemia (hemoglobin = 10.2 g/dL; reference value; 13-15 g/dL). HIV serology was positive. Plain chest radiography was normal. The abdominal ultrasonographic examination revealed moderate hepatic steatosis, concentric thickening of

the sigmoid and rectal wall, which was associated with increased echogenicity of the surrounding adipose tissue.

A digital rectal examination evidenced diffuse and hardened rectal mucosa showing irregular lumpiness without bleeding. Initially, a neoplastic lesion was the first diagnostic suspicion; therefore, an anoscopy was performed, which disclosed a grainy, friable rectum without easy bleeding, mucus or pus. Biopsies were performed. Complementary colonic examination was undertaken with rectosigmoidoscopy, which revealed diffuse hyperemia and edema of the rectal mucosa, speckled by multiple and small ulcerous lesions in a sort of "cobblestone" pattern (Figure 1). In the proximal rectum, a 1.5 cm-wide deep ulcer covered by fibrin was also present (Figure 2).

The histological examination revealed a marked chronic inflammatory process with epithelial ulceration and multiple histiocytes aggregates showing a granulomatous sketch (Figure 3). Acid-fast bacilli were positive by Ziehl-Neelsen stain (Figure 3D).

## DISCUSSION

Intestinal tuberculosis predominantly involves the ileocecal region.<sup>10</sup> Although the remaining colonic segments are rarely involved, the ascending, transverse, and sigmoid are the most affected.<sup>11-13</sup> Rectal involvement is even rarer and is often not well characterized.<sup>14</sup> Mukewar et al.<sup>15</sup> described a series comprising 37 cases of colonic tuberculosis in which only 5% showed rectal involvement.

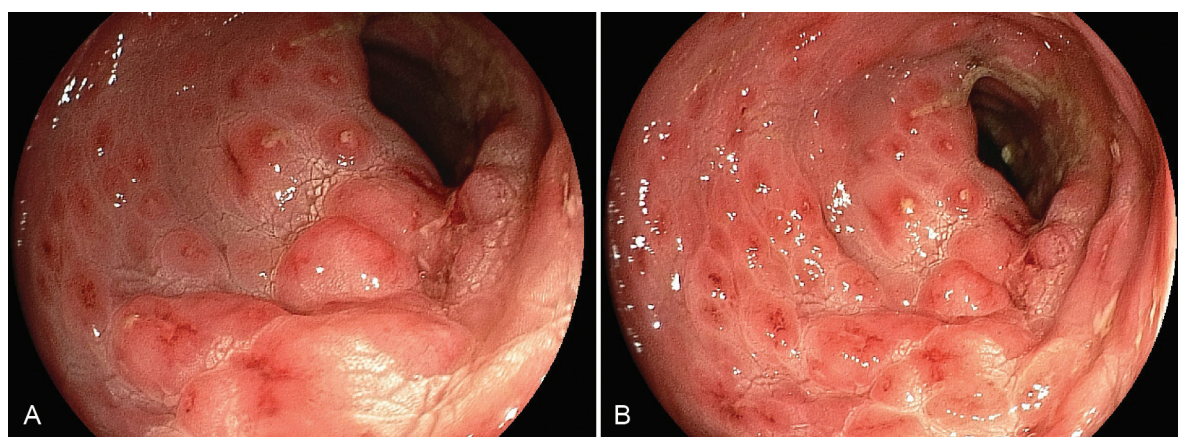

**Figure 1. A, B** - Endoscopic view of the rectum showing hyperemia and edema of the rectal mucosa, speckled by multiple and small ulcerous lesions in a sort of "cobblestone" pattern.

The colonic infection is almost invariably secondary or concomitant with pulmonary disease. It is believed that swallowing the infected sputum is the route of GI infection. Approximately 20–25% of the GI tuberculosis cases present concomitantly pulmonary infection.<sup>11</sup> Isolated forms arise by contaminated milk ingestion (although this is rare these days due to the milk pasteurization process), hematogenic

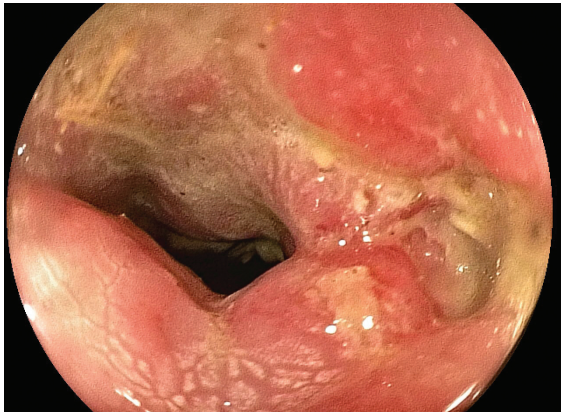

**Figure 2.** Endoscopic view of the rectum showing an isolated deep ulcer covered by fibrin.

dissemination, and the implanting of contiguous foci.<sup>6,7,16-20</sup>

Rectal tuberculosis is clinically varied. The most frequent symptoms are hematochezia, mucoid diarrhea, recurrent perianal fistulas (usually deep and presenting a purulent wound bed), diarrhea, constipation, tenesmus, and constitutional symptoms.<sup>11,21-23</sup>

The role of the flexible colonoscopy/rectosigmoidoscopy in the diagnosis of rectal/colonic tuberculosis is well established.<sup>12,24</sup> Superficial ulcers with irregular borders, nodularity, anorectal fistulas, and short and annular stenosis are the most frequent findings.<sup>12,25,26</sup> The differential diagnosis of this kind of rectitis involves Crohn's disease (cobblestone pattern lesions, linear ulcers that are also called aphthoid ulcers), or ulcerative colitis (continuous mucosa involvement with micro ulcers, pseudopolypoid, and submucosa vascular pattern derangement).

The histological finding of granulomatous chronic inflammation with caseous necrosis is highly characteristic of tuberculosis, although the positive

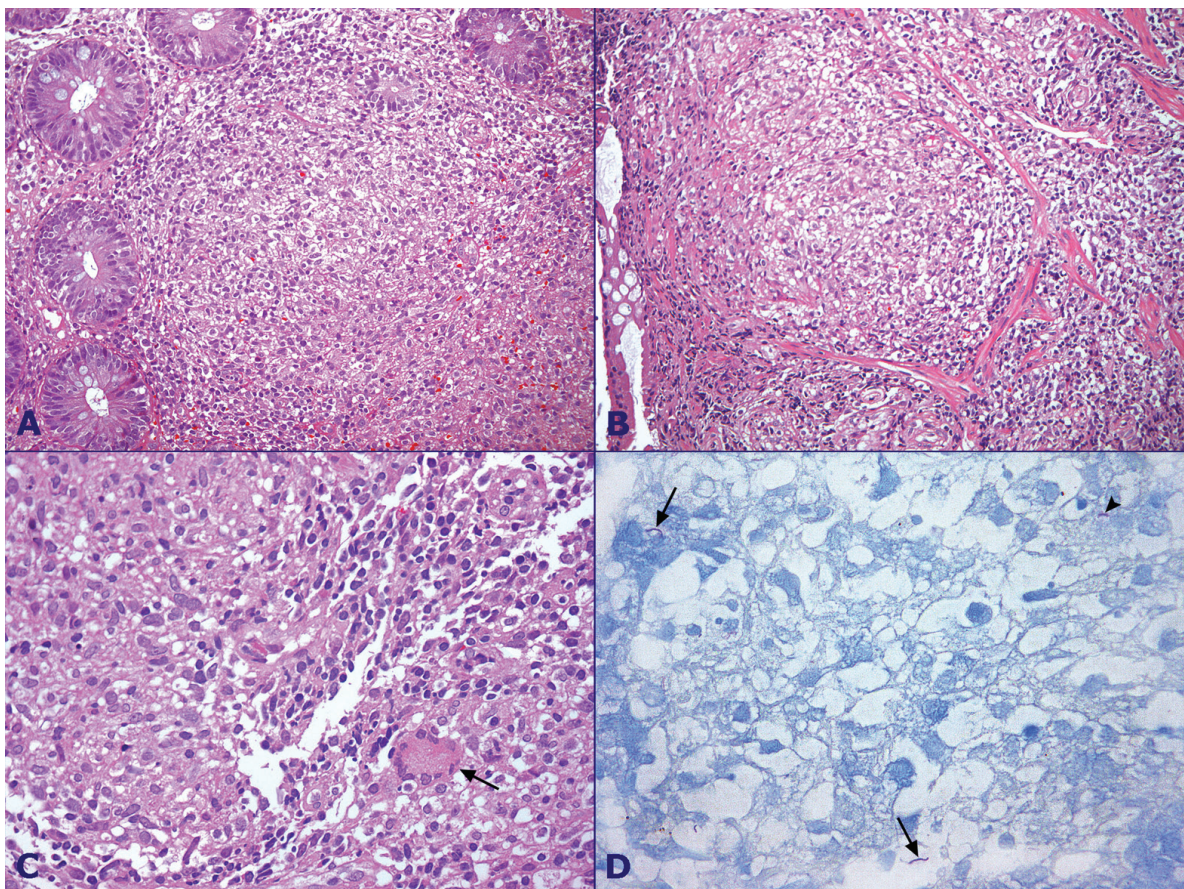

**Figure 3.** Photomicroscopy of the rectal mucosa. **A, B, C** - Ill-defined confluent granulomas without caseous necrosis within the rectal submucosa. In **B** - epithelioid cells (arrow) and a giant multinucleated cell (arrowhead) are shown. (H&E, 200X, 200X, and 400X, respectively); **D** - Acid-fast bacillus (arrow) (Ziehl-Neelsen, 1000X).

culture for *Mycobacterium tuberculosis* and/or the presence of acid-fast bacilli by Ziehl-Neelsen staining are the gold-standard diagnostic methods. However, superficial biopsies may not reveal the presence of bacilli, and the positivity of cultures can reach up to 36% of the cases.<sup>26</sup>

The differential diagnosis includes Crohn's disease and malignancies. Unawareness of this entity remains the main cause of extensive surgical resection for presumed neoplasias.<sup>21,24,27</sup>

The treatment for anal and rectal tuberculous lesions should include conventional surgical treatment and a current anti-tuberculous drug regimen, which changes the prognosis of the rectal disease.<sup>28</sup> Surgery may be indicated in cases of sepsis, persistent stenosis after 3–6 months of treatment, difficulty in differentiating from neoplasia, or when malignancy coexists.<sup>29</sup> Currently in Brazil, the recommended treatment involves isoniazid and rifampin for 6 months plus pyrazinamide and ethambutol during the first 2 months.<sup>30</sup> Relapses in immunocompetent patients are rare after the specific anti-tuberculous treatment; therefore, early diagnosis is the cornerstone to prevent recurrences, as well as surgeries, of a curable disease.<sup>31</sup>

Rectal tuberculosis, although uncommon, has increased in incidence in immunocompromised patients. Therefore, the consideration of this diagnosis, in the differential diagnosis of perianal and rectal lesions that are unresponsive to conventional therapies, will avoid delay in diagnosis, treatment, and unnecessary surgical procedures.

## REFERENCES

1. Harland RW, Varkey B. Anal tuberculosis: report of two cases and literature review. *Am J Gastroenterol*. 1992;87(10):1488-91. PMID:1415111.
2. Ministério da Saúde (BR), Secretaria de Vigilância em Saúde. O controle de tuberculose no Brasil: avanços, inovações e desafios. *Bol Epidemiol*. 2014;44:1-13. Portuguese.
3. Lax JD, Haroutiounian G, Attia A, Rodriguez R, Thayaparan R, Bashist B. Tuberculosis of the rectum in a patient with acquired immune deficiency syndrome. Report of a case. *Dis Colon Rectum*. 1988;31(5):394-7. Portuguese. <http://dx.doi.org/10.1007/BF02564895>. PMID:3366040.
4. Lopes L, Certo M, Ramada J, et al. Tuberculose intestinal. *J Port Gastreterol*. 2004;11:25-9. Portuguese.
5. Loureiro MP, Cruz P, Fontana A, Weigmann SC, Shibata M. Tuberculose intestinal – diagnóstico e ressecção minimamente invasivos. *Rev Bras Vídeocir*. 2006;4:13-6. Portuguese.
6. Sá Ribeiro FA, Alves ALF. Doenças inflamatórias e infecciosas. In: Vieira OM, Chaves CP, Manso JEF, Eulálio JMR, editors. *Clínica cirúrgica: fundamentos teóricos e práticos*. São Paulo: Atheneu; 2000. p.253-58. Portuguese.
7. Grisi SJFE, Cardoso AC, Bellizia L, Escobar AMU. Tuberculose peritoneal: relato de caso e comparação de métodos diagnósticos. *Pediatria (Santiago)*. 2001;23:100-5. Portuguese.
8. Chuttani HK, Sarin SK. Intestinal tuberculosis. *Ind J Tub*. 1985;32:117-25.
9. Clarke DL, Thomson SR, Bisetty T, Madiba TE, Buccimazza I, Anderson F. A single surgical unit's experience with abdominal tuberculosis in the HIV/AIDS era. *World J Surg*. 2007;31(5):1087-96, discussion 1097-8. <http://dx.doi.org/10.1007/s00268-007-0402-8>. PMID:17426896
10. Paustian FF, Marshall JB. Intestinal tuberculosis. In: Berk JE, editor. *Bockus gastroenterology*. Philadelphia: WB Saunders, 1985. p. 2018-36.
11. Pujari BD. Experience with tuberculosis of the large bowel. *Indian J Surg*. 1989;51:57-64.
12. Shah S, Thomas V, Mathan M, et al. Colonoscopic study of 50 patients with colonic tuberculosis. *Gut*. 1992;33(3):347-51. <http://dx.doi.org/10.1136/gut.33.3.347>. PMID:1568653
13. Chawla S, Mukerjee P, Bery K. Segmental tuberculosis of the colon (a report of ten cases). *Clin Radiol*. 1971;22(1):104-9. [http://dx.doi.org/10.1016/S0009-9260\(71\)80030-2](http://dx.doi.org/10.1016/S0009-9260(71)80030-2). PMID:5551330
14. Puri AS, Vij JC, Chaudhary A, et al. Diagnosis and outcome of isolated rectal tuberculosis. *Dis Colon Rectum*. 1996;39(10):1126-9. <http://dx.doi.org/10.1007/BF02081413>. PMID:8831528
15. Mukewar S, Mukewar S, Dua KS. Tuberculosis of the colon: endoscopic features with prospective follow-up after anti-tuberculosis treatment. *Gastrointest Endosc*. 2007;65(5):AB253.
16. Rubio T, Gaztelu MT, Calvo A, et al. Abdominal tuberculosis. *An Sist Sanit Navar*. 2005;28(2):257-60. <http://dx.doi.org/10.4321/S1137-66272005000300010>. PMID:16155622
17. Barreto JBP, Carneiro Neto JD, Lima Filho PWL, Souza YLMS. Tuberculose entérica com fístula colo-cutânea espontânea: relato de caso. *Rev Bras Coloproct*. 2003;23:108-11. Portuguese.
18. Torres Filho SR. Tuberculose. In: Tavares W, Marinho LAC, editors. *Rotinas de diagnóstico e tratamento das*

- doenças infecciosas e parasitárias. São Paulo: Atheneu; 2005. p. 1023-40. Portuguese.
19. Tovo CV, Mondin M, Schneider NC, Damo DF. Tuberculose intestinal: relato de dois casos. *Mom & Perspec Saúde*. 2003;16:32-5. Portuguese.
  20. Neves JS, Dettoni VV, Pissinali CS, Peçanha PM. Tuberculose. In: Neves J, editor. *Diagnóstico e tratamento das doenças infectuosas e parasitárias*. 2nd ed. Rio de Janeiro: Guanabara Koogan; 1983. p. 496-524. Portuguese.
  21. Gupta OP, Dube MK. Tuberculosis of gastroin-intestinal tract: with special reference to rectal tuberculosis. *Indian J Med Res*. 1970;58(8):979-84. PMID:5494016.
  22. Chaudhary A, Gupta NM. Colorectal tuberculosis. *Dis Colon Rectum*. 1986;29(11):738-41. <http://dx.doi.org/10.1007/BF02555322>. PMID:3769689
  23. Rai RR, Nijhawan S, Bhargava N, Nepalia S, Pokharna DS. Rectal tuberculosis: a case report. *Indian J Tuberc*. 1993;40:35-7.
  24. Hawley PR, Wolfe HR, Fullerton JM. Hypertrophic tuberculosis of the rectum. *Gut*. 1968;9(4):461-5. <http://dx.doi.org/10.1136/gut.9.4.461>. PMID:5677281
  25. Bhargava DK, Kushwaha AK, Dasarathy S, Shriniwas, Chopra P. Endoscopy diagnosis of segmental colonic tuberculosis. *Gastrointest Endosc*. 1992;38(5):571-4. [http://dx.doi.org/10.1016/S0016-5107\(92\)70519-7](http://dx.doi.org/10.1016/S0016-5107(92)70519-7). PMID:1397913
  26. Bhargava DK, Tandon HD, Chawla TC, Shriniwas, Tandon BN, Kapur BM. Diagnosis of ileocecal and colonic tuberculosis by colonoscopy. *Gastrointest Endosc*. 1985;31(2):68-70. [http://dx.doi.org/10.1016/S0016-5107\(85\)71995-5](http://dx.doi.org/10.1016/S0016-5107(85)71995-5). PMID:3922847
  27. Chen WS, Leu SY, Hsu H, Lin JK, Lin TC. Trend of large bowel tuberculosis and the relation with pulmonary tuberculosis. *Dis Colon Rectum*. 1992;35(2):189-92. <http://dx.doi.org/10.1007/BF02050677>. PMID:1735323
  28. Alyoune M, Nadir S, Merzouk M, et al. [Tuberculous anal fistulas. 13 cases]. *Ann Gastroenterol Hepatol (Paris)*. 1994;30(1):9-11. PMID:8192422. French.
  29. Singh V, Kumar P, Kamal J, Prakash V, Vaiphei K, Singh K. Clinicocolonoscopy profile of colonic tuberculosis. *Am J Gastroenterol*. 1996;91(3):565-8. PMID:8633510.
  30. Alvarez Conde JL, Gutiérrez Alonso VM, Del Riego Tomás J, García Martínez I, Arizcun Sánchez-Morate A, Vaquero Puerta C. [Perianal ulcers of tubercular origin. A report of 3 new cases]. *Rev Esp Enferm Dig*. 1992;81(1):46-8. PMID:1547035
  31. Bokhari I, Shah SS, Inamullah, Mehmood Z, Ali SU, Khan A. Tubercular fistula-in-ano. *J Coll Physicians Surg Pak*. 2008;18(7):401-3. PMID:18760061.

**Conflict of interest:** None

**Submitted on:** July 14, 2014

**Accepted on:** August 19, 2014

### Correspondence

Serviço de Endoscopia – Hospital Universitário – Universidade de São Paulo  
Av. Prof. Lineu Prestes, 2565, Cidade Universitária – São Paulo/SP – Brazil  
Cep 05508-000

**Phone** +55 (11) 3091-9308

**E-mail** [sissabaylon@yahoo.com.br](mailto:sissabaylon@yahoo.com.br)